

Prostate cancer imaging

Imaging in the Diagnosis and Management of Prostate Cancer

Peter L. Choyke MD

Molecular Imaging Program, National Cancer Institute
National Institutes of Health, Bethesda, MD



Disclosures

- Inventor of US-Government owned patents:
 - A method of MRI-TRUS Fusion biopsy
 - A method of computer aided diagnosis (CAD) of prostate cancer
 - Another method of CAD for prostate cancer
 - A method of photoimmunotherapy
- CRADAs with GE, Philips, Philips-In vivo, Rakuten Medical-Aspyrian
- No financial disclosures to report

Diagnosing prostate cancer.

Men >50 years of age get routine screening prostate specific antigen (PSA) blood test

If they see a urologist they may get a digital rectal exam

If either are abnormal they undergo a transrectal prostate biopsy

Ultrasound guided biopsy

Problems with the Transrectal Ultrasound Guided Biopsy

Underdiagnosis



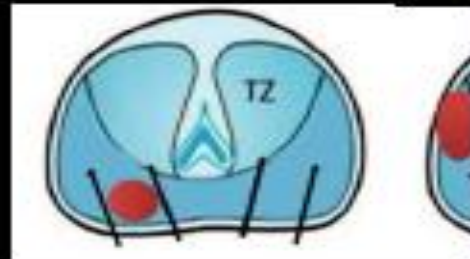

Poor Sampling

Overdiagnosis



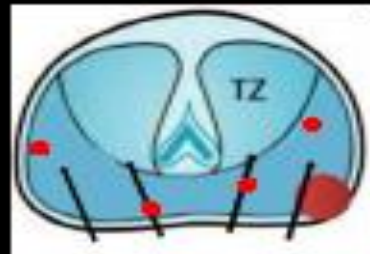

Spectrum of diseases

Prostate Cancer is a Spectrum of Diseases



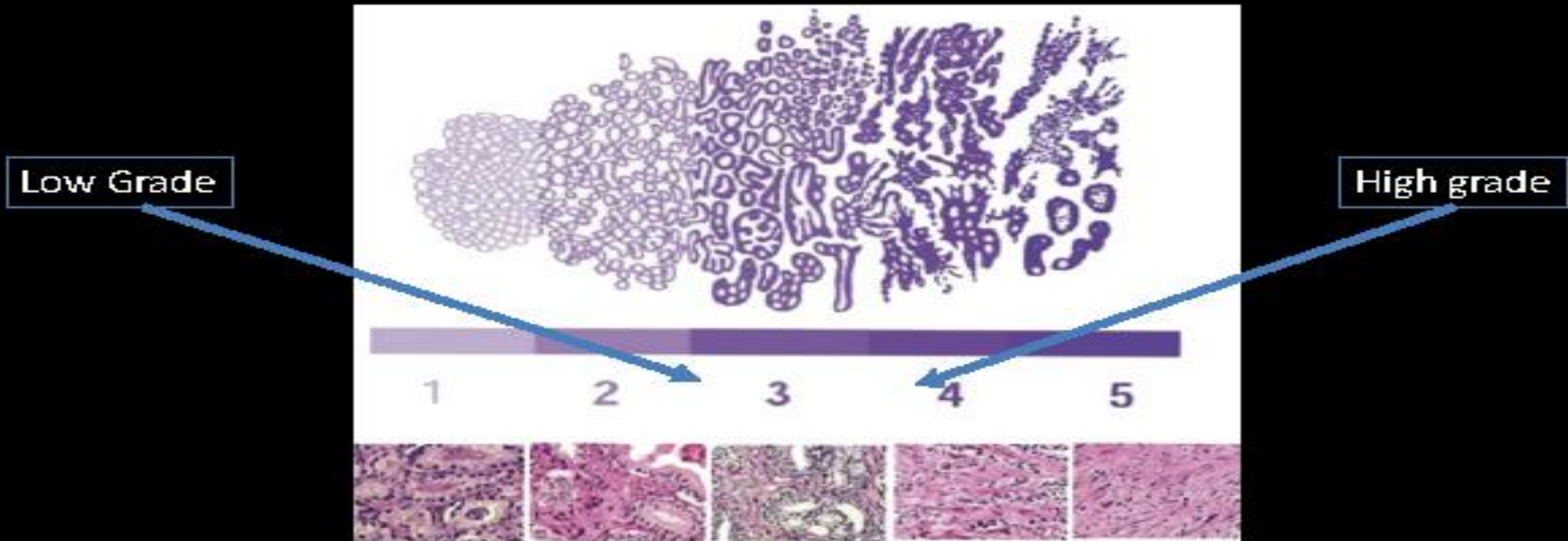

Prostrate cancer treatment

For men with low grade cancers: Active Surveillance

For men with intermediate-high grade: Radiation Therapy or Surgery

PSA tests are obtained to monitor for recurrence

**~30% of men will show rising PSA indicating possible recurrence
Known as “biochemical recurrence”**

Prostate Cancer can spread to nodes and bones: metastatic prostate cancer

Treated with androgen deprivation therapy (ADT): met Castrate sensitive PCA

When ADT fails: metastatic Castrate resistant PCA

Pca progression

Background: PCa is progression of “states”

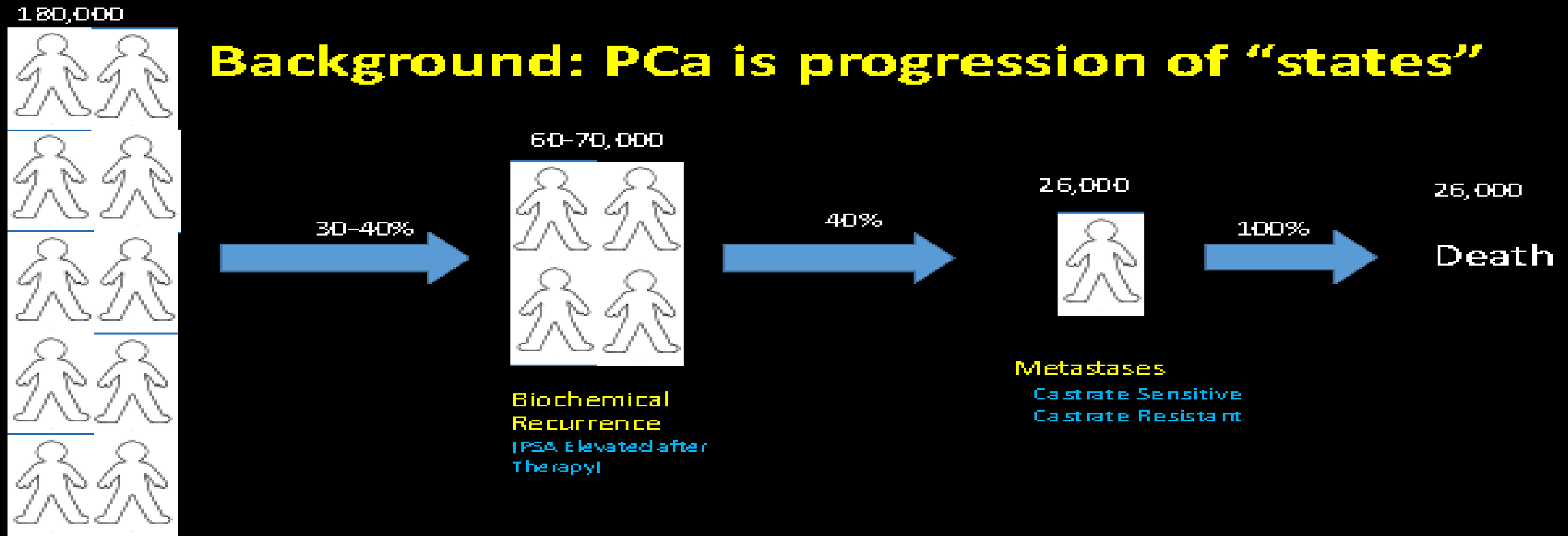

Primary Treatment

Ken Pienta, PCF 2017
Howard Scher JCO 2005

Diagnosis

Diagnosis



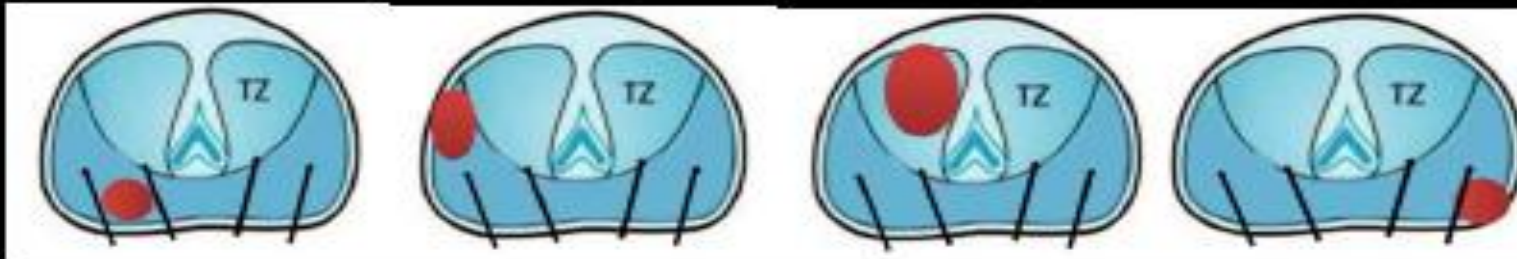

"Why is the prostate the only organ in the body that is biopsied blind?" Peter Pinto, MD circa 2003

Multi-parametric MRI

Multi-parametric Prostate MRI



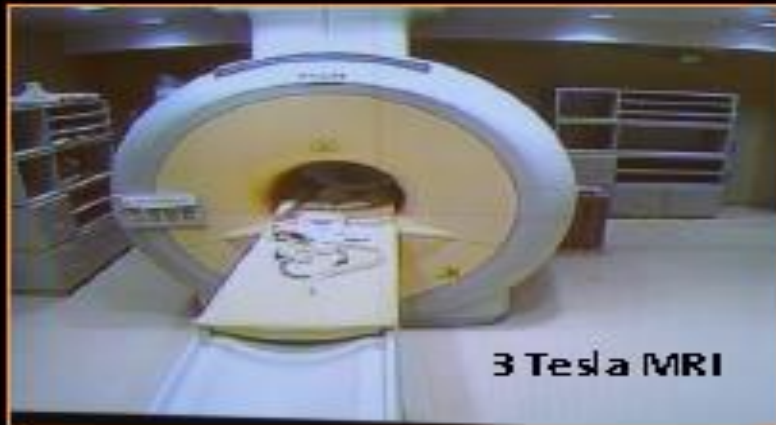

3 Tesla MRI

T2 Weighted MRI
Diffusion Weighted MRI (DWI)
Dynamic Contrast Enhanced MRI (DCE)



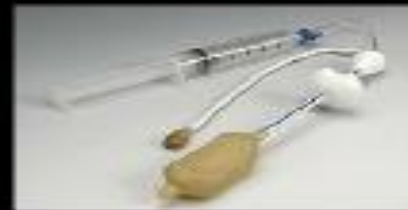

Endorectal coil



16-channel
cardiac coil



Baris Turkbey, MD

MRI physics

MRI Physics 101



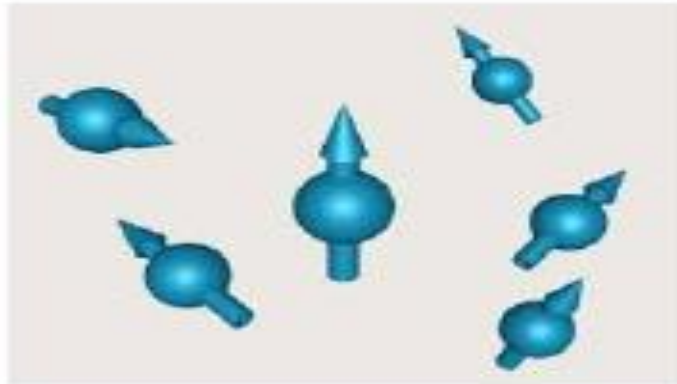

Protons in space: no field

Protons in magnetic field



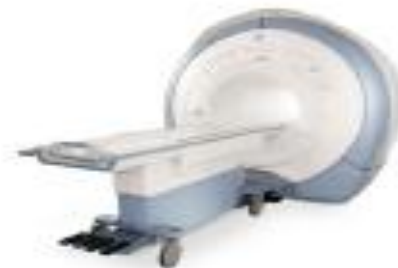

MRI physics

MR Physics



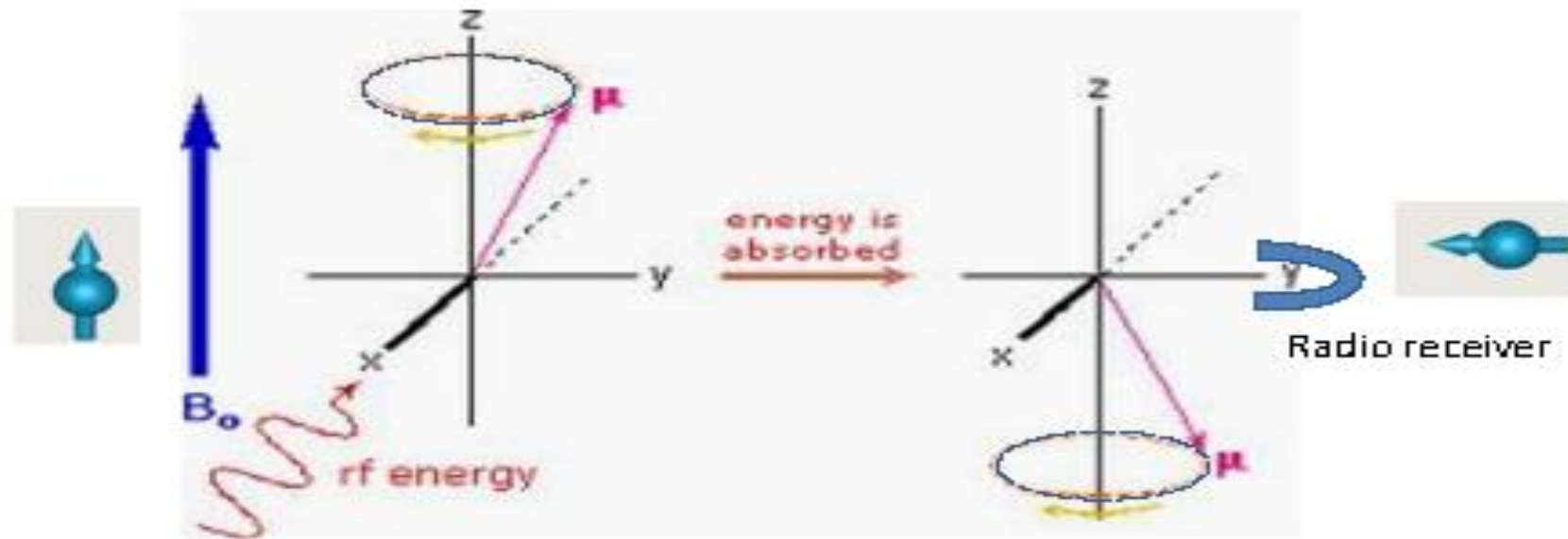

MRI anatomy

Anatomy of an MRI



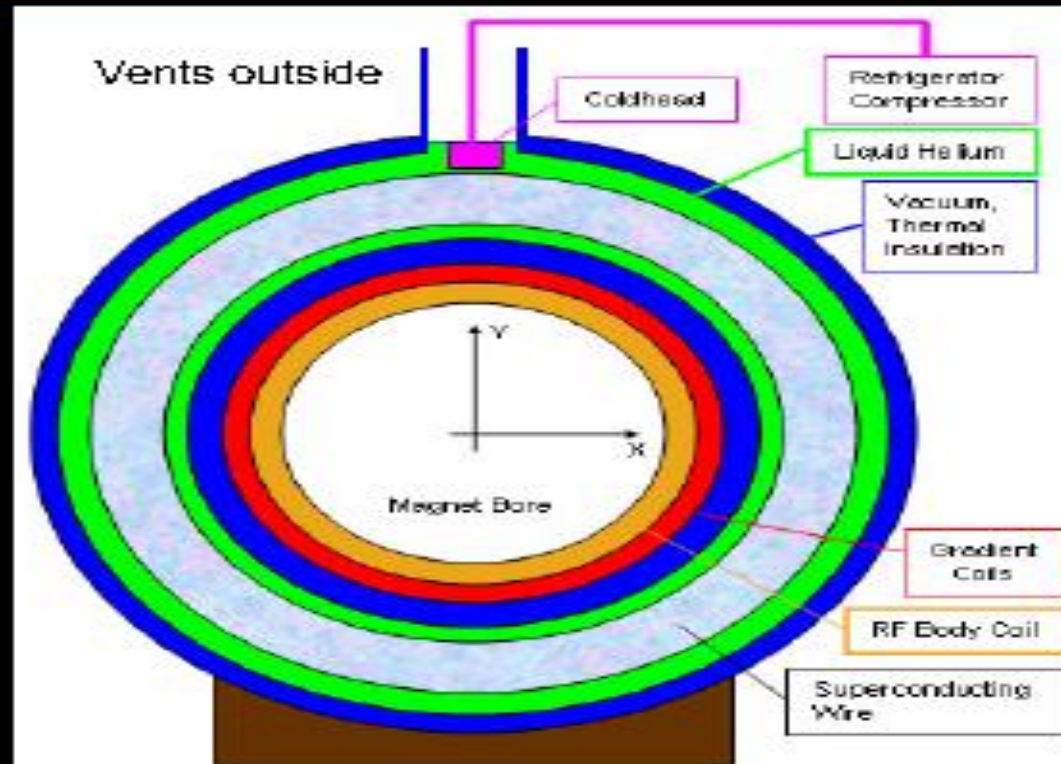

MRI Imaging

1



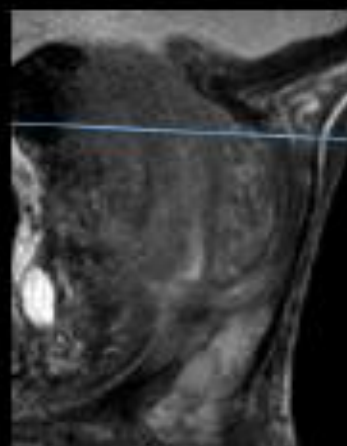

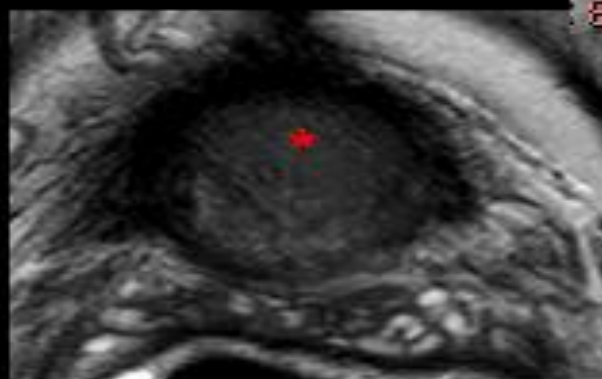

801 - 18 >

64 y.o. with rising
PSA after multiple negative
biopsies

Midline base
anterior central
gland lesion

T2

T2 +

DWI +

DCE +

Highly suspicious

< 1231 - 215 >



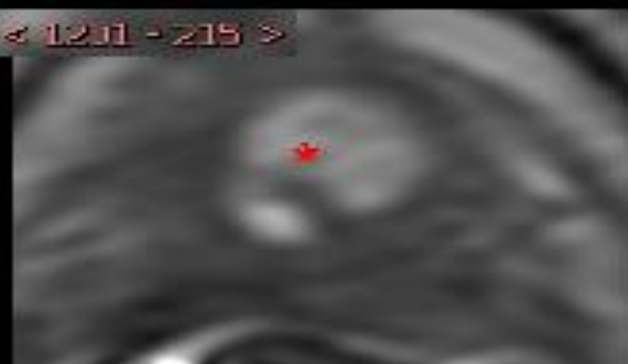

DCE

< 702 - 344 >



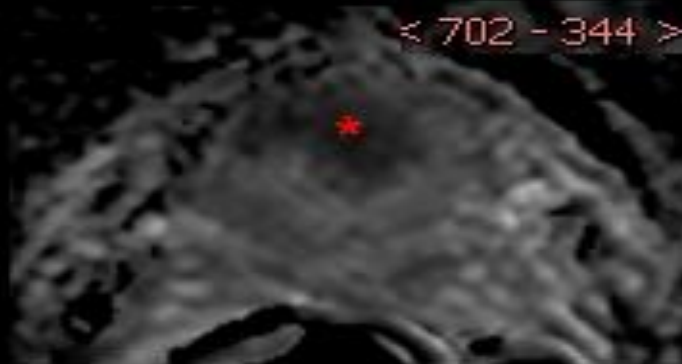

ADC map

Tumor detection

74-year-old man, PSA=7.33ng/dl, 2 prior negative TRUS guided biopsy



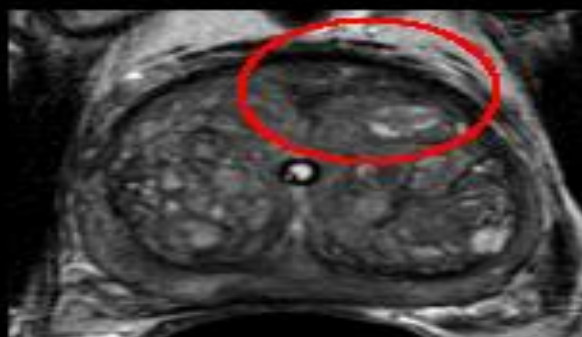

T2



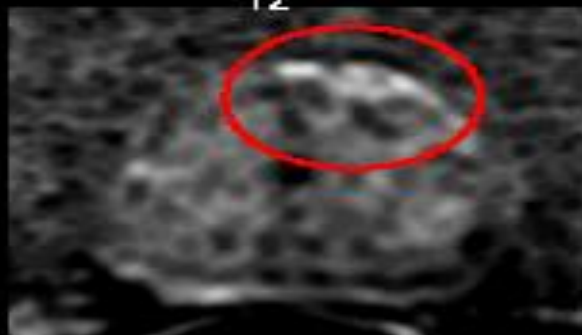

Diffusion-high b-value



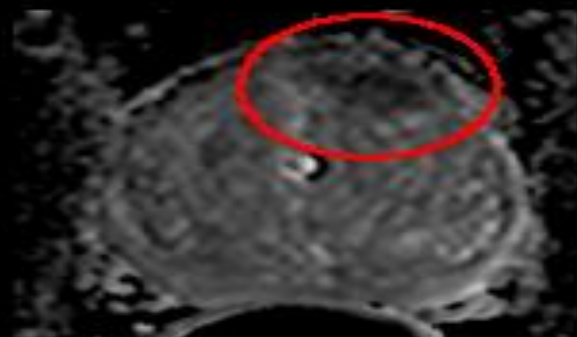

Diffusion-ADC



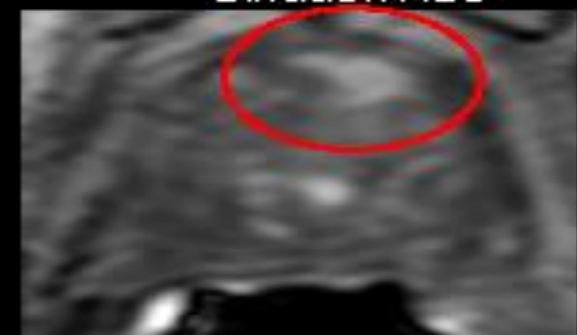

Dynamic contrast enhanced MRI

Left mid
anterior
TZ-1.8cm

Gleason 3+4 (60% core involvement)

Prostate tumor

72-year old man with a serum PSA=38.6ng/dl with 3 prior TRUS guided biopsies



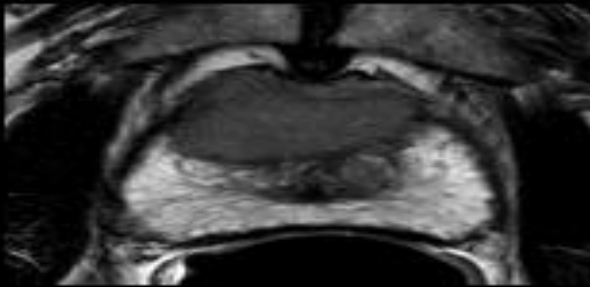

T2W MRI



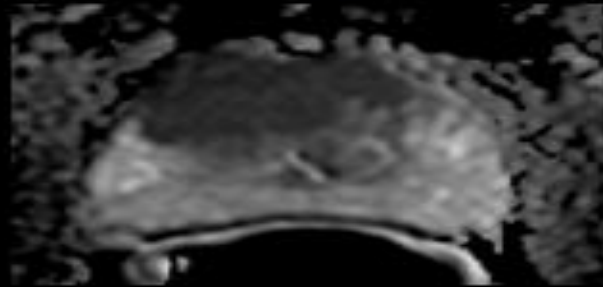

ADC map



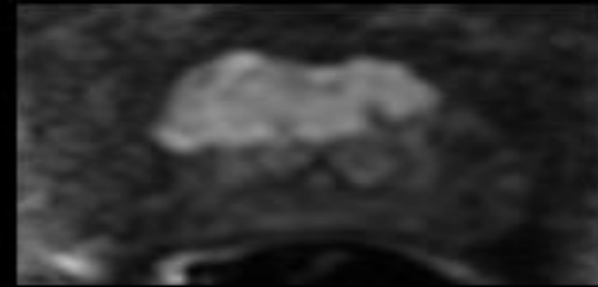

B=2000 DWI



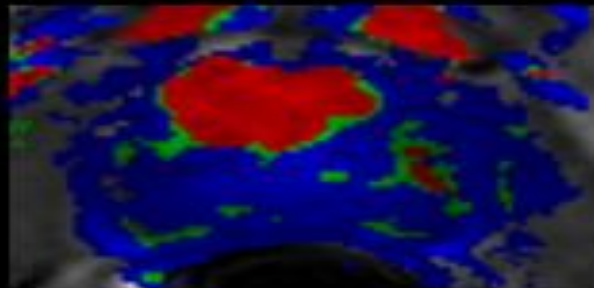

Color encoded
contrast
enhancement



Brad Wood, MD

Prostate fusion

Prostate Fusion-targeted biopsy workflow



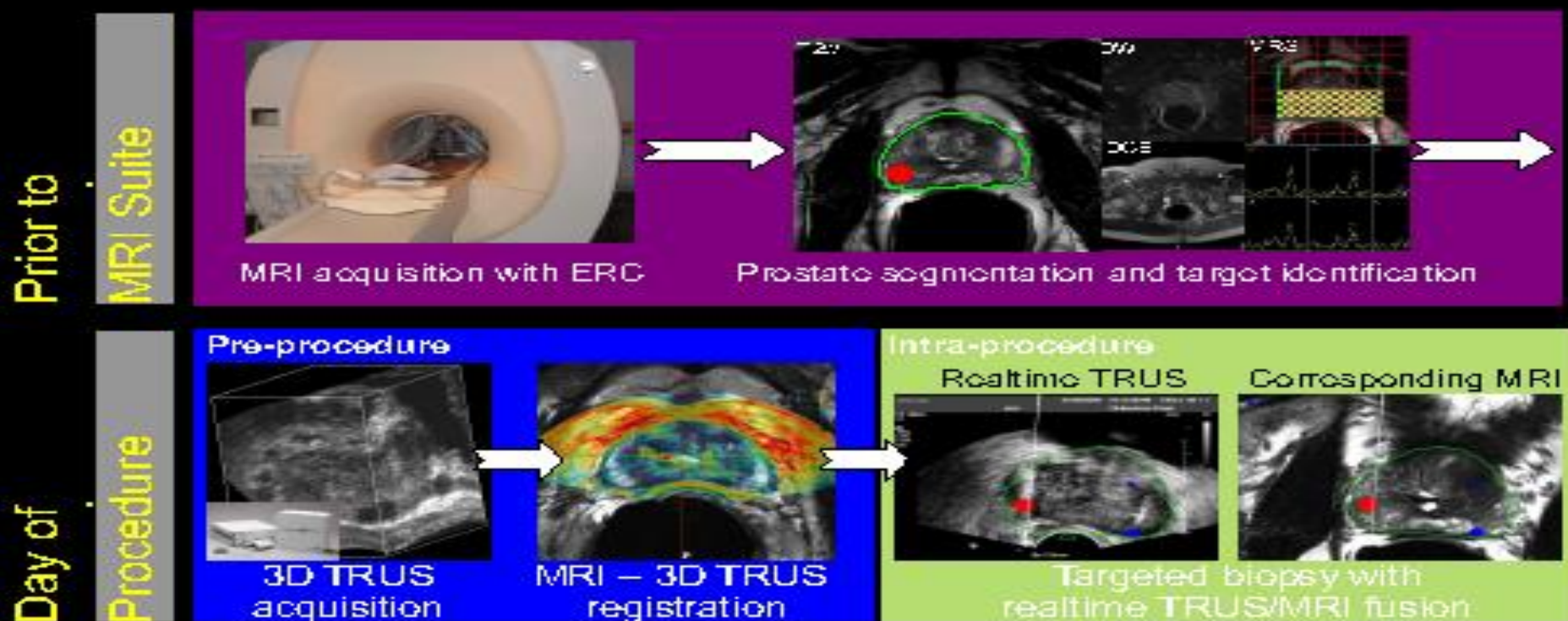

Prostate tumor Ultrasound fusion



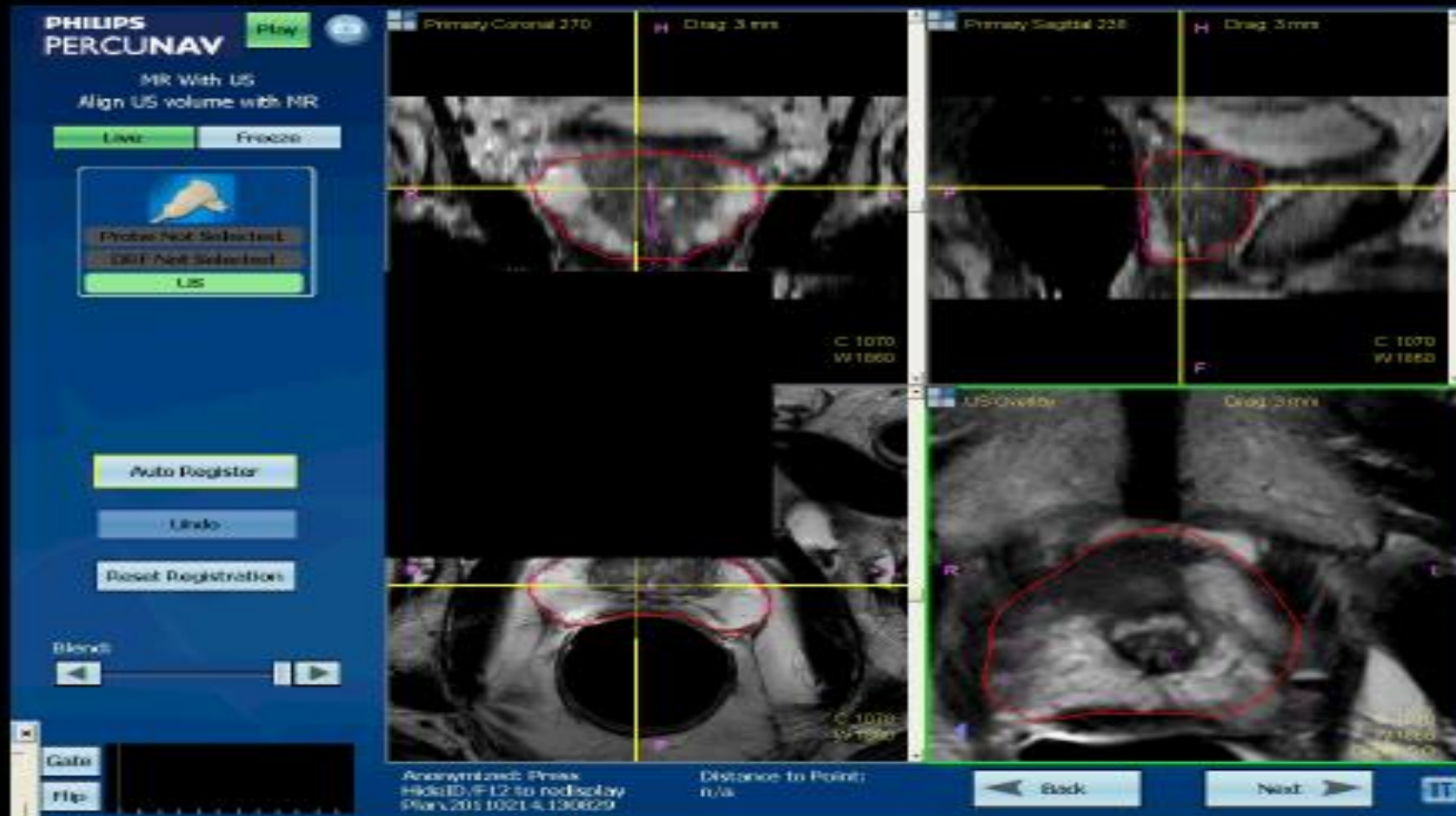

Ultrasound fusion

Original Investigation

Comparison of MR/Ultrasound Fusion-Guided Biopsy With Ultrasound-Guided Biopsy for the Diagnosis of Prostate Cancer

M. Minhaj Siddiqui, MD; Soroush Rais-Bahrami, MD; Baris Turkbey, MD; Arvin K. George, MD; Jason Rothwax, BS; Nabeel Shakir, BS; Chinonyerem Okoro, BS; Dima Raskolnikov, BS; Howard L. Parnes, MD; W. Marston Linehan, MD; Maria J. Merino, MD; Richard M. Simon, DSc; Peter L. Choyke, MD; Bradford J. Wood, MD; Peter A. Pinto, MD

- Key findings in over 1000 cases
 - 30% increase in the diagnosis of high-risk cancers using targeted biopsy
 - 17% decrease in the diagnosis of clinically-insignificant low risk cancers

Siddiqui M et al. JAMA. 2015

PRECISION study

PRECISION Study: 25 site study



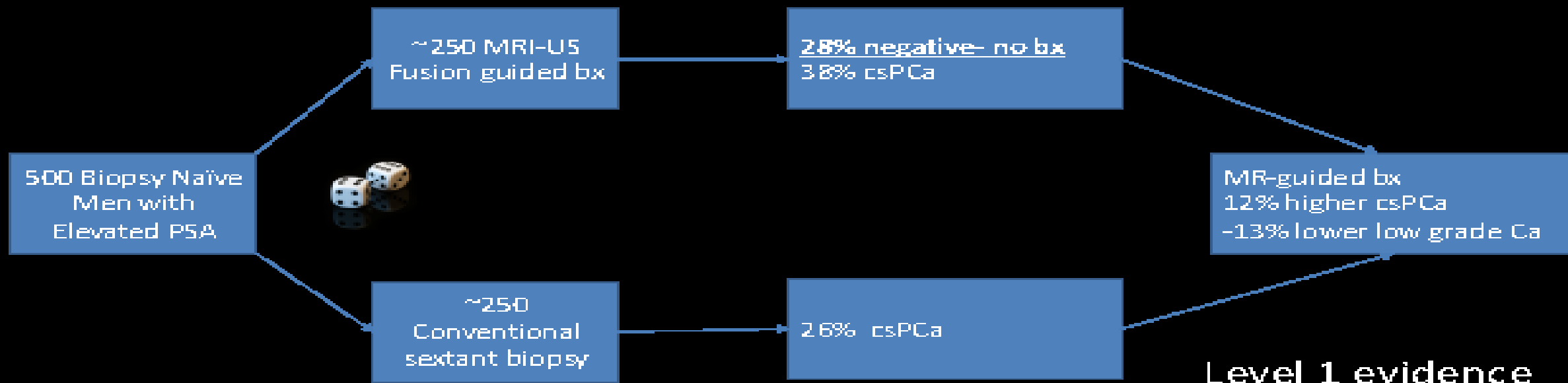

Prostate imaging development

The Development of Prostate Imaging and Image Guided Biopsy 2000-2016



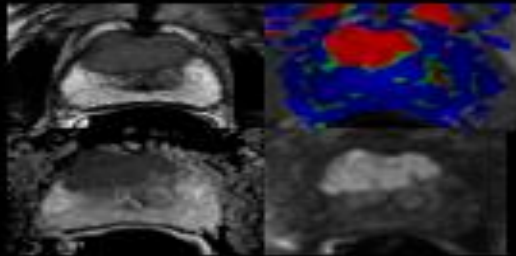

Multiparametric MRI 2000's



In gantry biopsy 2003-6



MRI-TRUS-GPS-2006



Clinical MR-TRUS Fusion 2008



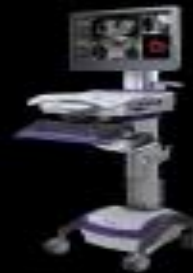

Commercial MR-TRUS fusion
Devices 2013



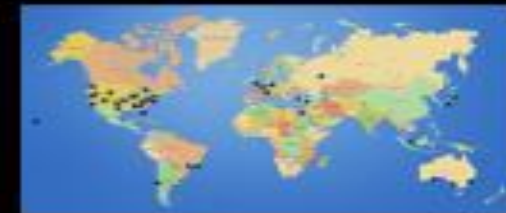

World wide- Image
Guided Bx (IGB) 2018

TRUS fusion industry

MRI TRUS Fusion Industry since 2010

MR-TRUS Fusion Software (Manufacturer)	US Image Acquisition	Method of Registration	Tracking System	Manipulation	Sampling Route	Targeting
Antaris (Eigen)	Manual	Non rigid	Mechanical Arm with encoders	Via Mechanical Arm	Transrectal	Prostate,ve
Biolot (GeoScan)	Manual	Rigid	Seppen with digital encoders	Via Seppen	Transrectal or Transperineal	Prostate,ve
BiopSoc (MedCom)	Manual	Rigid	Seppen with digital encoders	Via Seppen	Transperineal	Prostate,ve
RealTime Virtual Sonography (Hitachi)	Manual	Rigid	Electromagnetic	Freehand	Transrectal or Transperineal	Prostate,ve
UroNav (Invivo/Philips)	Manual	Rigid	Electromagnetic	Freehand	Transrectal	Prostate,ve
Urostation (Kodak)	Automatic	Non rigid	3D Ultrasound	Freehand	Transrectal	Re,transprostate,ve
Variscan (Varian Medical System)	Manual	Rigid	Seppen with digital encoders	Via Seppen	Transperineal	Prostate,ve
Virtual Navigator (Esaote)	Manual	Rigid	Electromagnetic	Freehand	Transrectal	Prostate,ve

Laser ablation

Focused Laser Ablation-Local Therapy



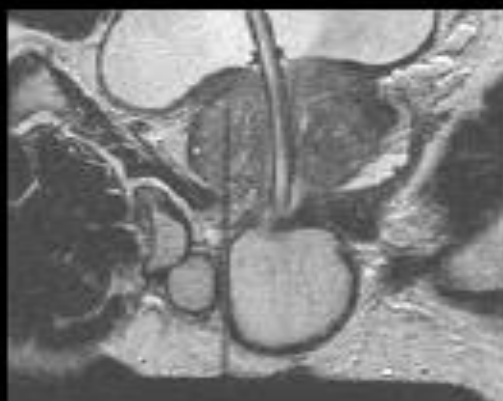

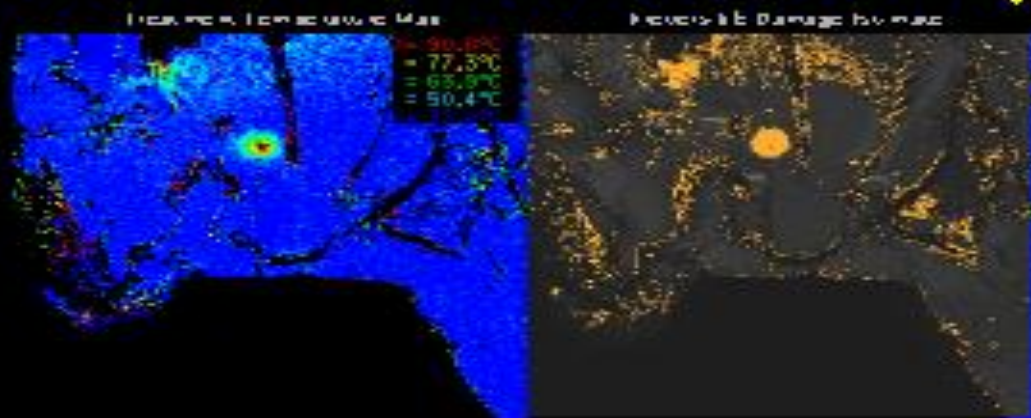

Test dose
3.75 W for 34 sec

Laser Doses
12 W for 32, 25 and 63 sec

Damage 18 mm by 17 mm

Temperature safety limits
were set to protect the
urethra, shutting down the
laser power automatically.



Baris Turkbey



Peter Pinto



Brad Wood



Cancer views



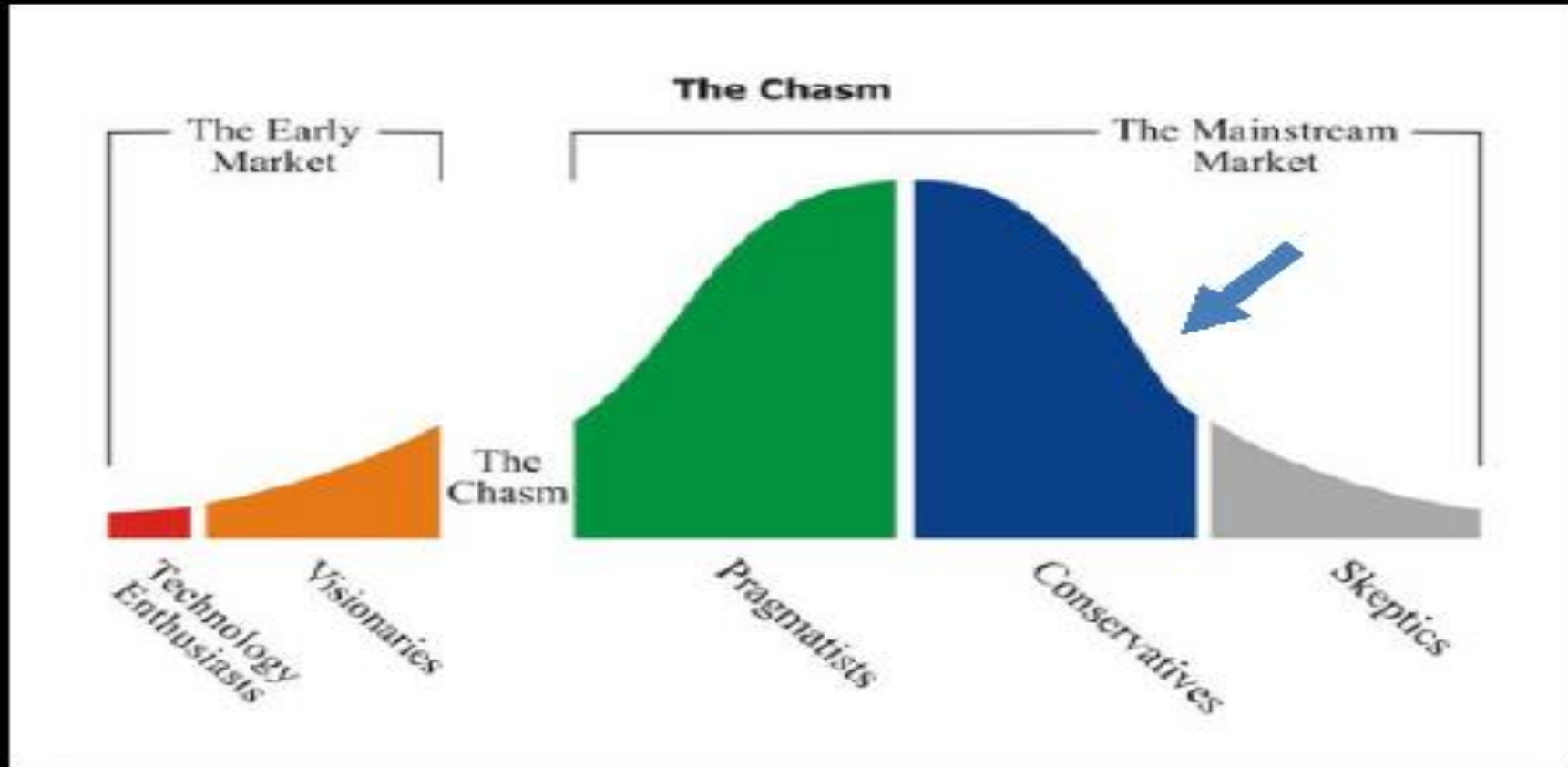

Lack of standards

Lack of Standards: Prostate Imaging, Reporting and Data System Version 2 (PI-RADSv2)

- Each lesion is scored PI-RADS 1 to 5
 - Rules:
 - Score each T2W, DWI, DCE separately
 - In PZ DWI predominates
 - In TZ T2 predominates
 - DCE MRI helps in equivocal cases
 - What does a PIRADS score mean:
 - Likelihood of diagnosing a Clinical Significant (\geq ISUP2) Prostate Cancer
 - PIRADS 5 ~60-70%
 - PIRADS 4 ~40-50%
 - PIRADS 3 ~15-20%



The Tower of Babel by
Pieter Bruegel the Elder
(1583)

False negative rate

The MR negative lesion: False negative rate = 5-20%



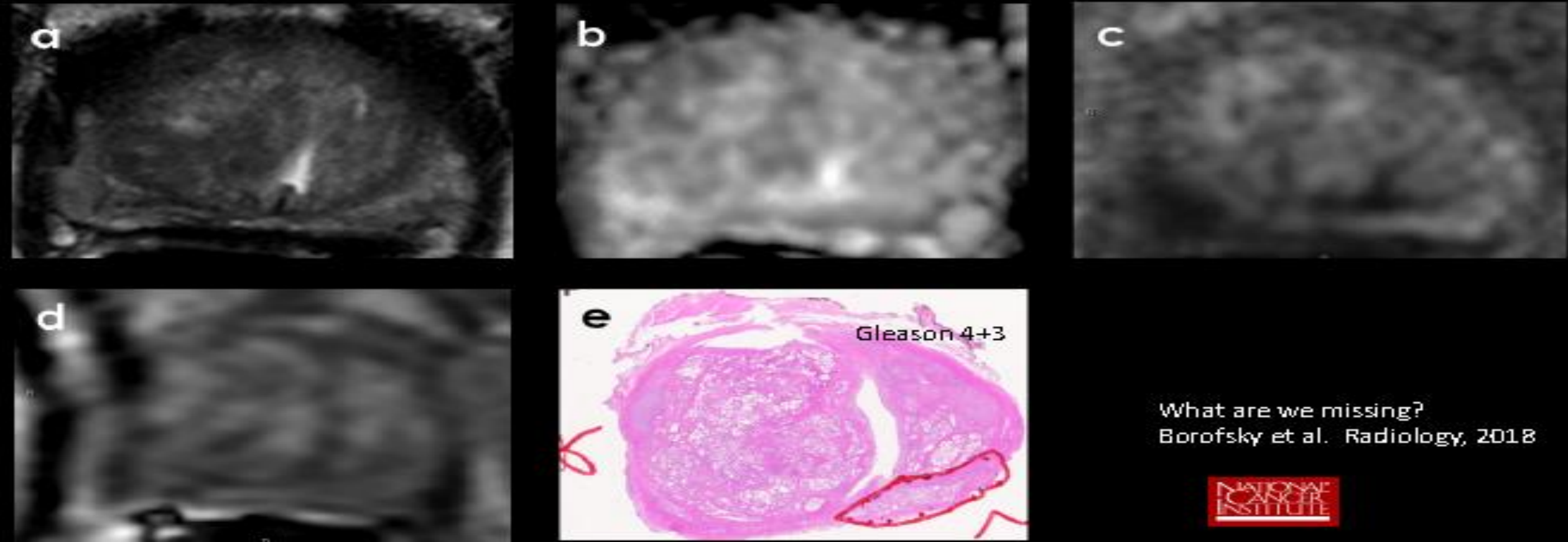

What are we missing?
Borofsky et al. Radiology, 2018

MR-based mold

Patient-Specific MR-based Mold

Shah et al. Rev Sci Instrum. 2009 Oct; 80(10):104304 (Research Highlight for Oct'09 issue)

T2W



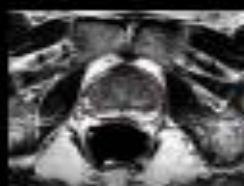

Printed
at CIT, NIH



Tissue Blocks Obtained from Prostatectomy Specimen



Marcelino Bernardo

Artificial intelligence sensitivity

Is Artificial Intelligence More Sensitive?

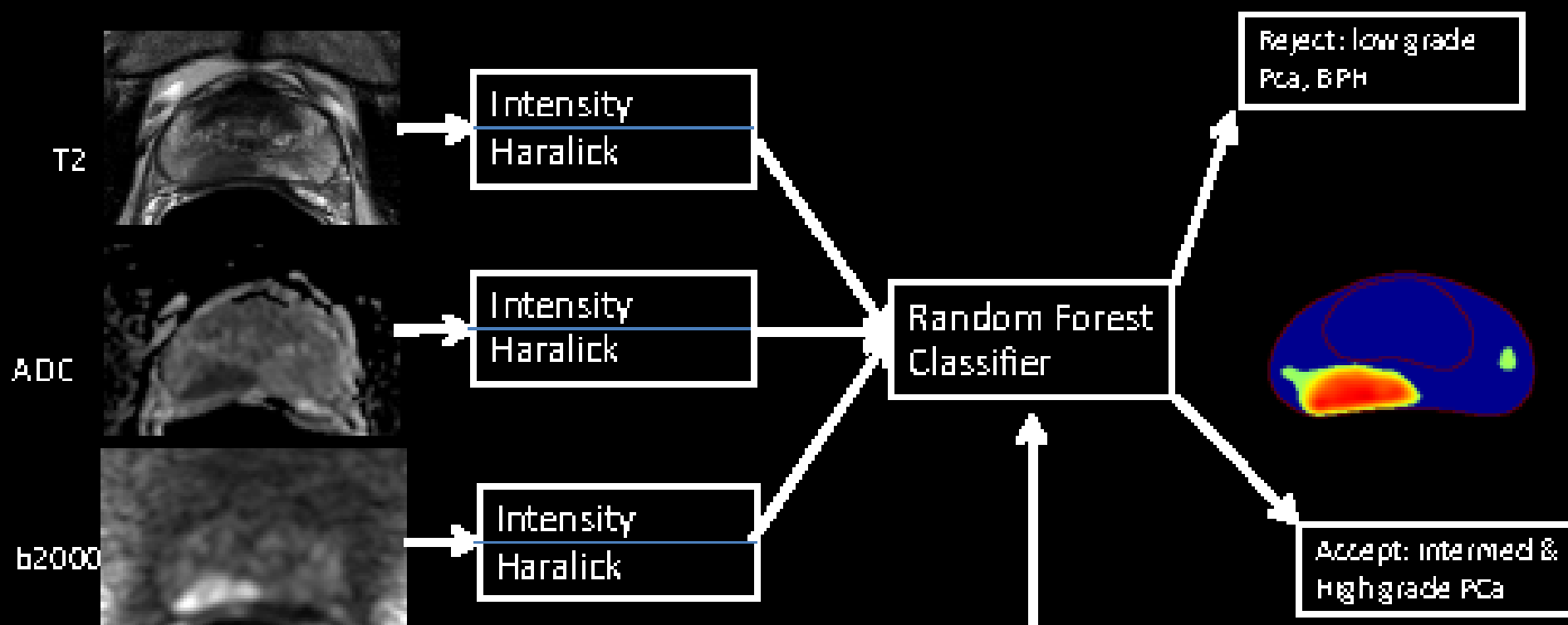

AI outperforms humans

AI Outperforms Trained Human Readers in Defining Lesion Contours



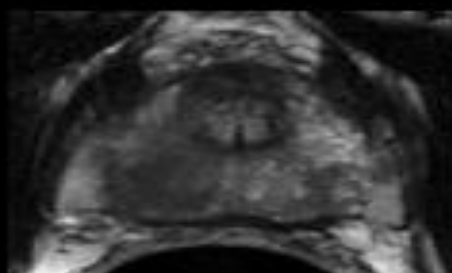

T2W



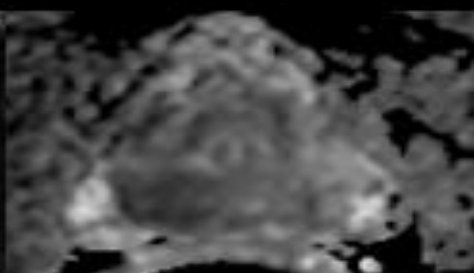

ADC



CAD



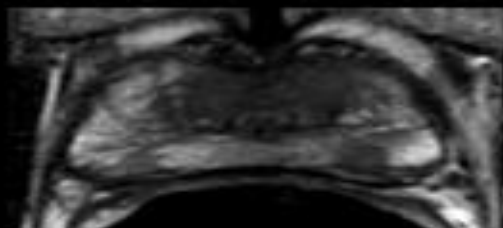

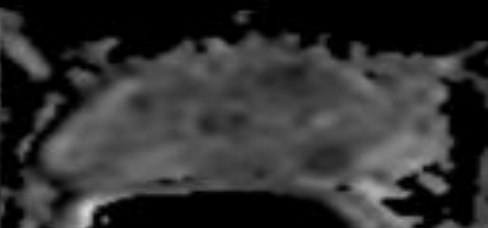

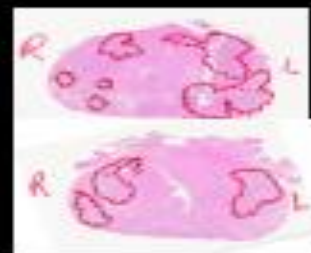

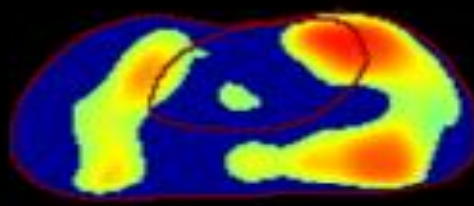

MRI summary

Prostate MRI Summary

- MRI-US Fusion biopsy detects more clinically significant cancers and fewer insignificant cancers
- Level one evidence supports MR guided biopsy in lieu of sextant biopsies
- Concern over “missed” csPCa on MRI can be mitigated by
 - Continued observation
 - Consideration of clinical factors (PSA density)
 - Computer Aided Diagnosis (CAD)

Brachytherapy

61 year old male, PSA=5.54ng/ml S/P
brachytherapy 5 years ago



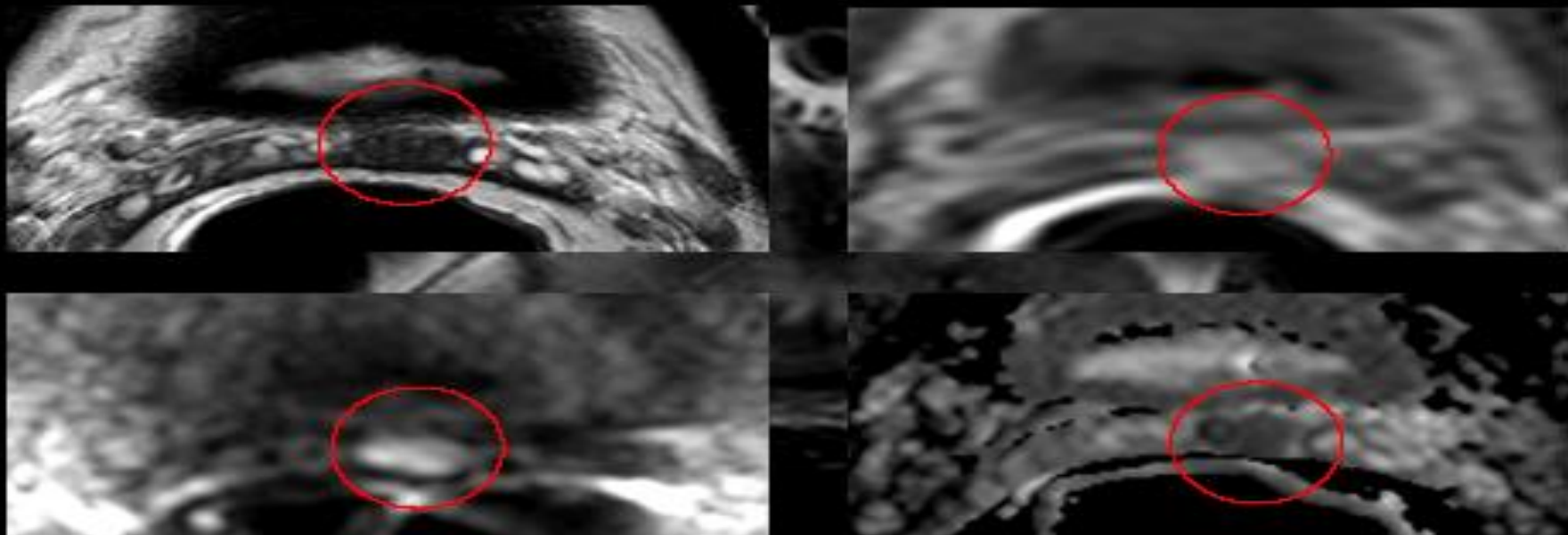

12 core systemic bx negative
Gleason 4+3 Pca in left SV

Prostate cancer progression

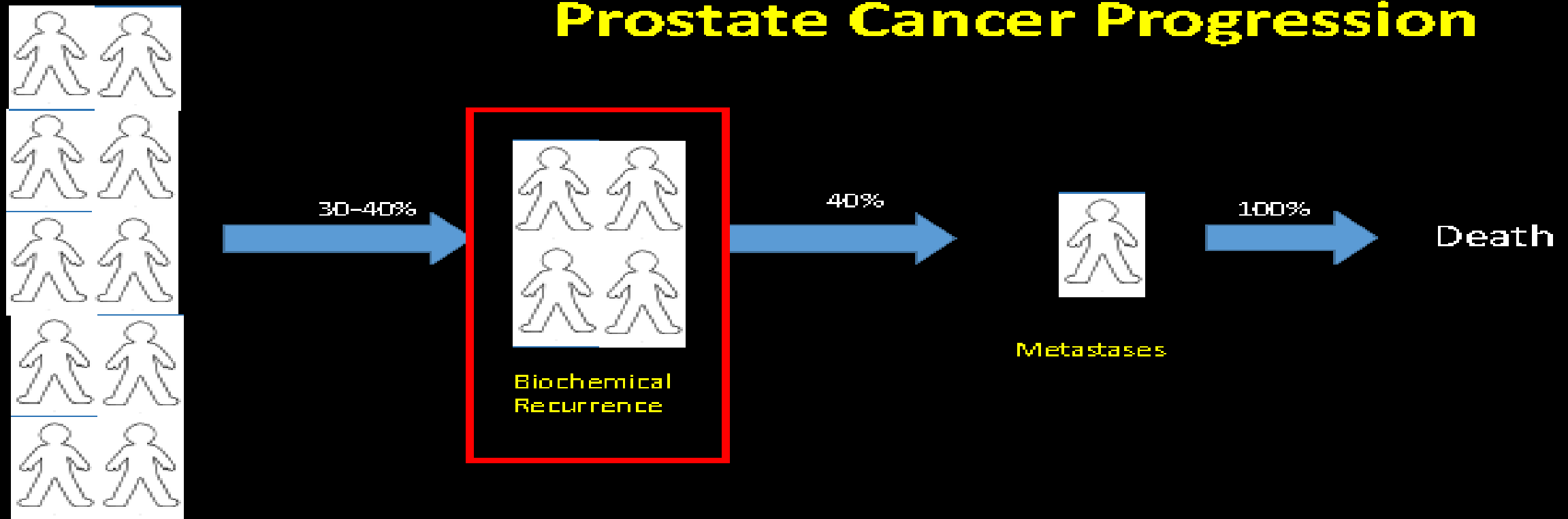

Primary Treatment

Ken Pienta, PCF 2017
Howard Scher JCO 2005

Prostate cancer history

Natural History of Prostate Cancer



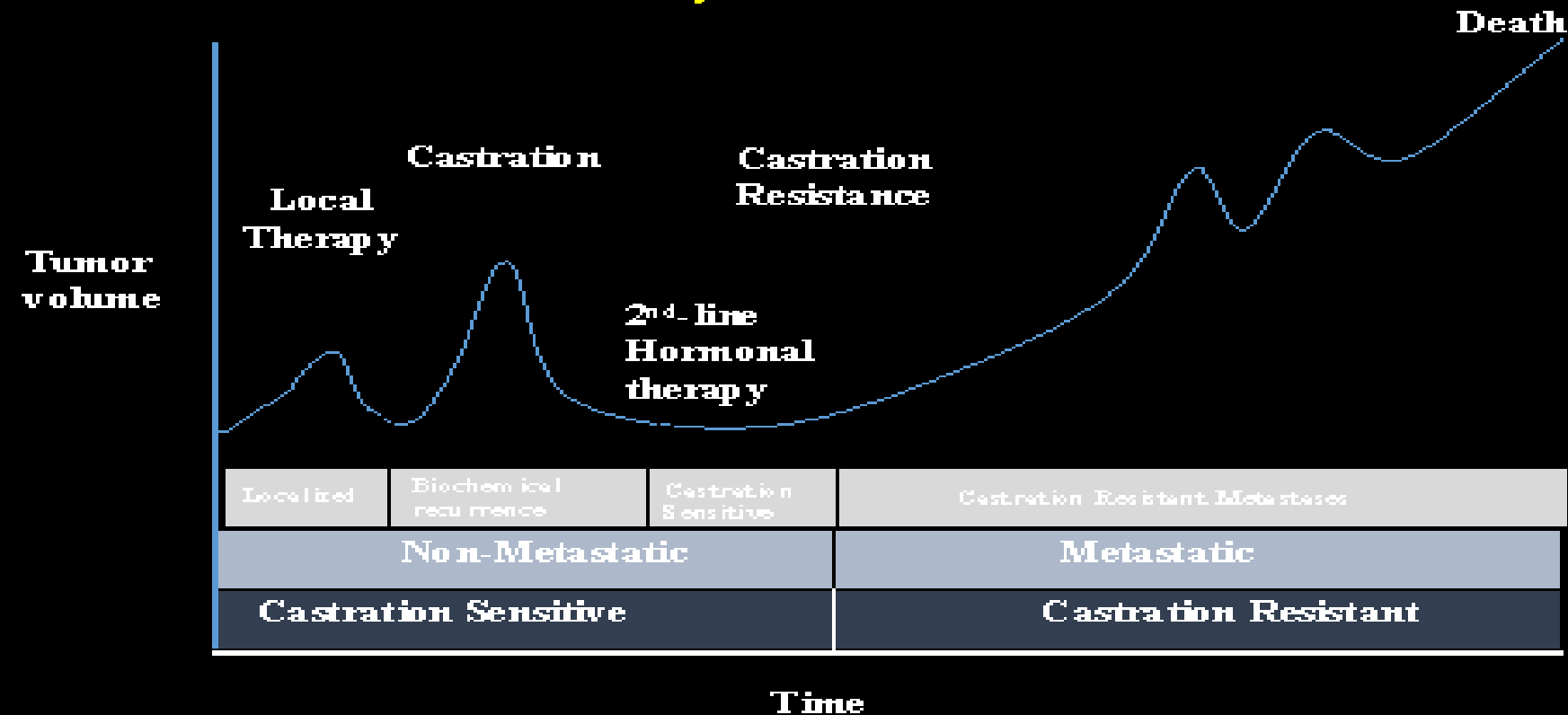

Prostate specific membrane antigen

Prostate Specific Membrane Antigen (PSMA)

- PSMA (prostate specific membrane antigen) is a transmembrane protein, which is highly expressed in many prostate cancers, particularly high grade cancers.
- Urea-based compounds have high affinity for the enzymatic domain of PSMA and are used for PET imaging



Marty Pomper MD PhD

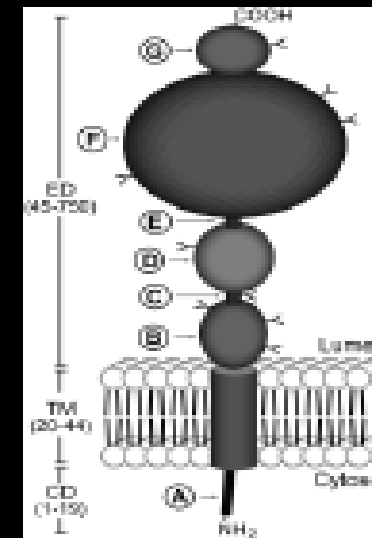

PSMA receptor

<http://map.onlinelibrary.wiley.com/doi/10.1002/psma.201700001>

^{18}F

Very high sensitivity (pM-nM)
Quantitative
 \pm Spatial resolution 3-4mm



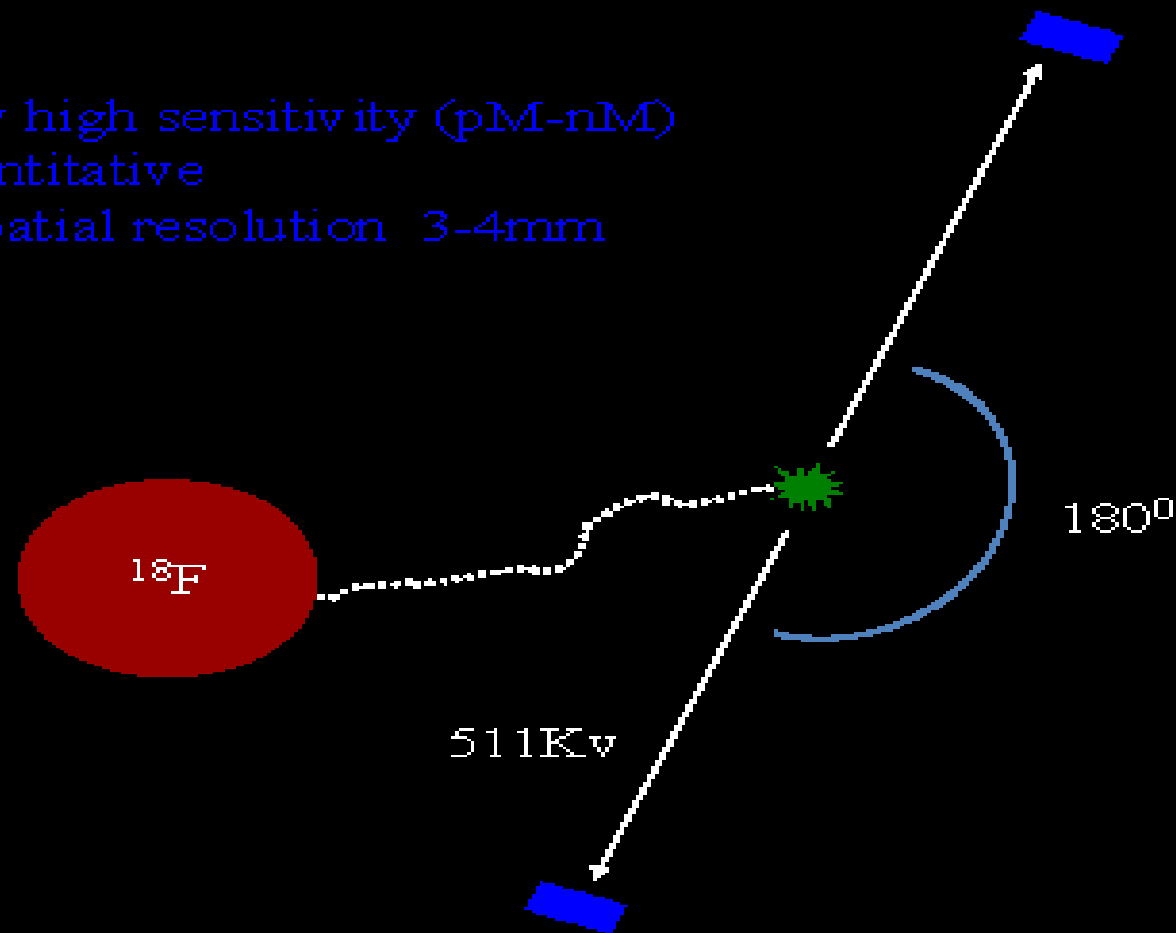

PET/CT camera

PET/CT Camera

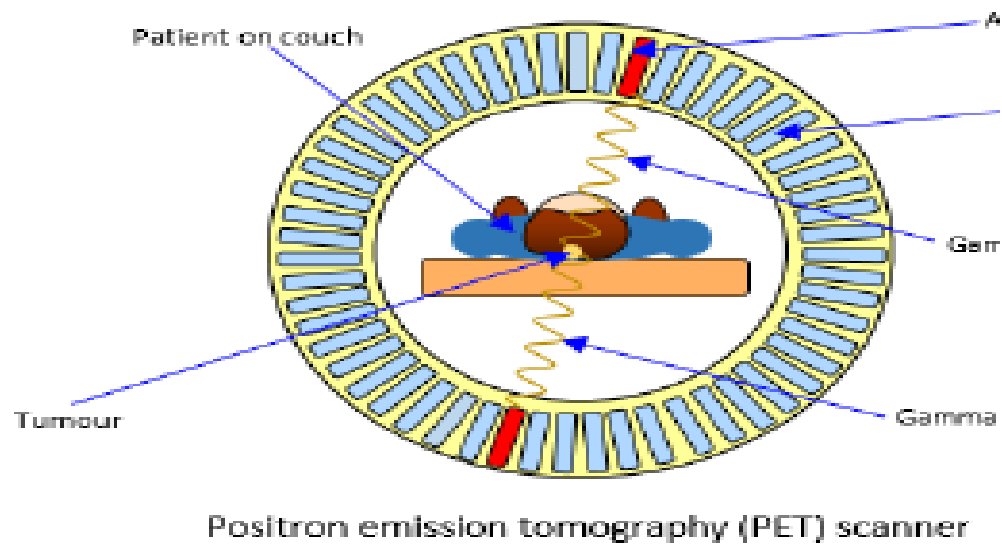

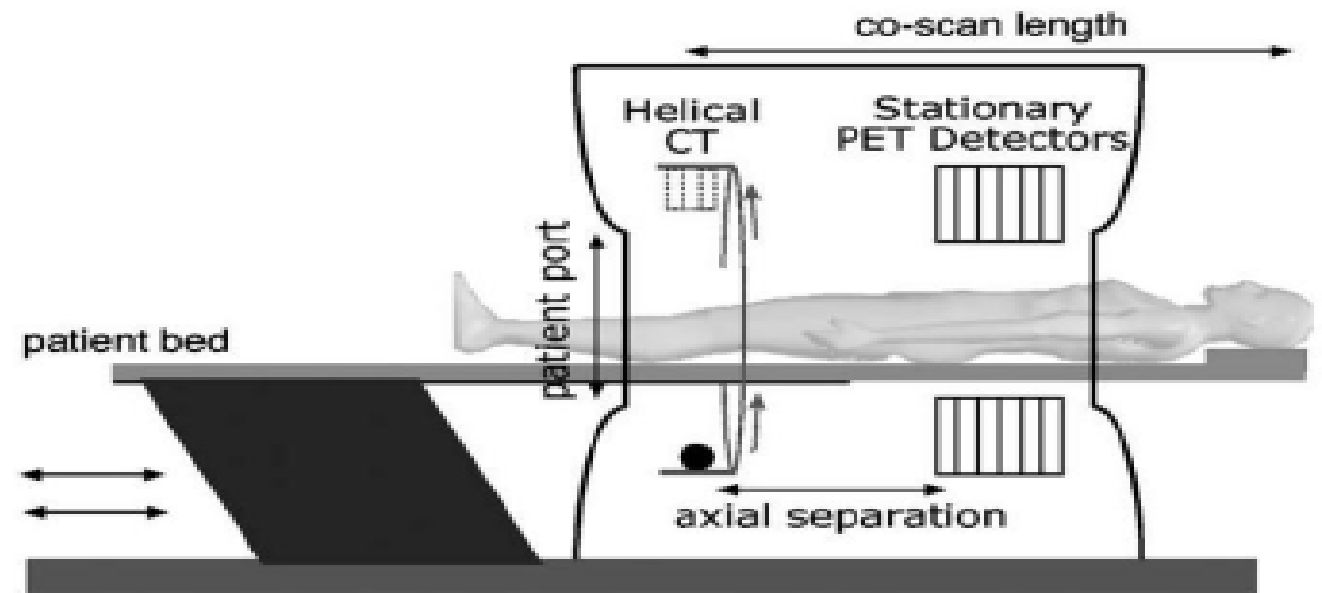

PET-CT scanners

PET-CT scanners



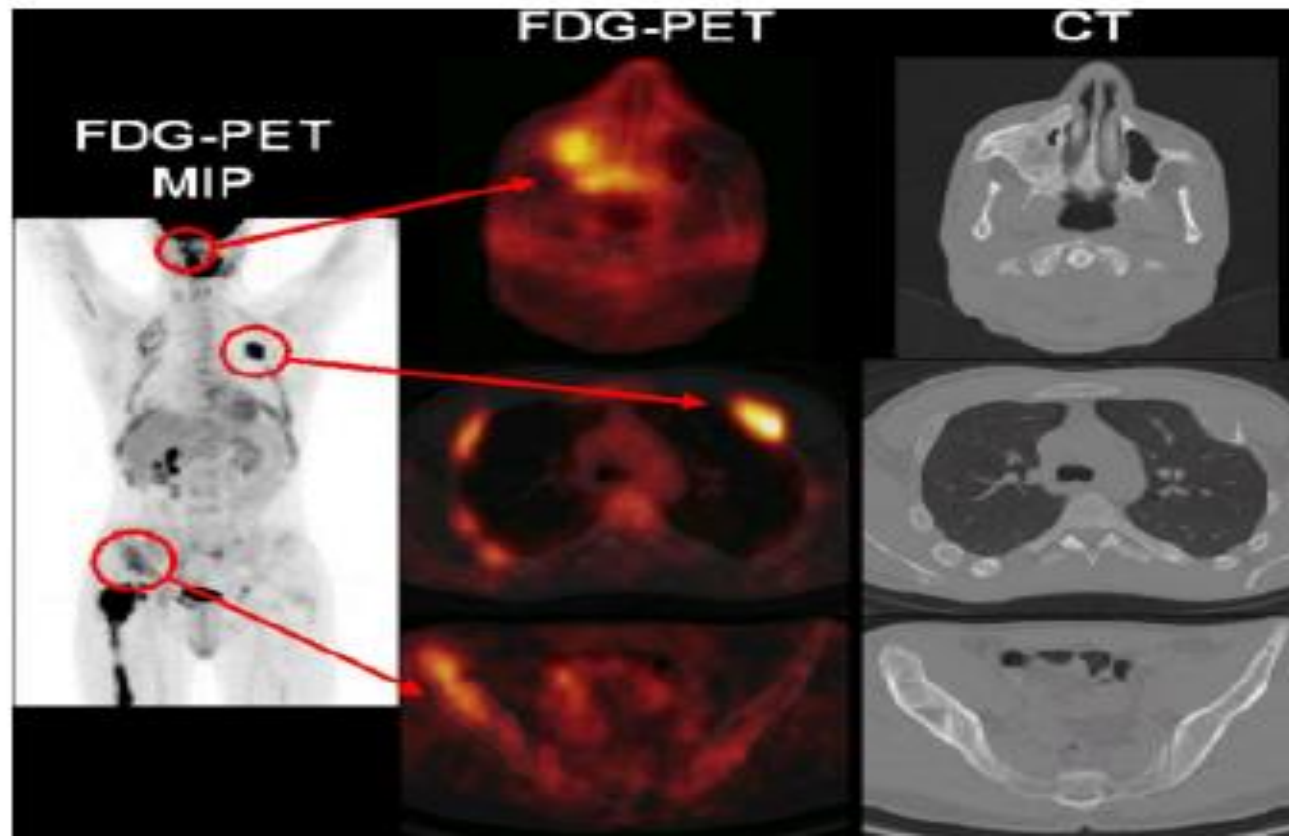

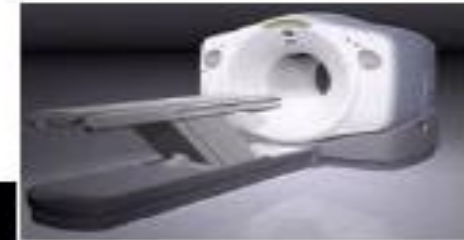

NeXT project ligands

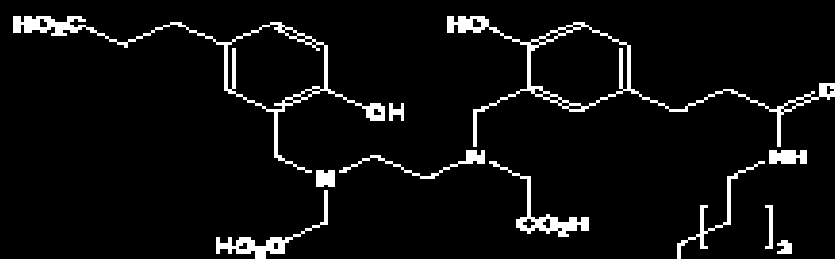

Glu-NH-CO-NH(Lys)(Ala)-EBED-CO

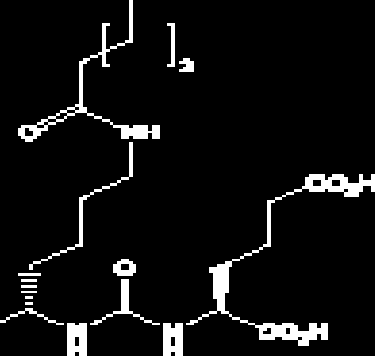

Urea binding motif

In square, common to all structures



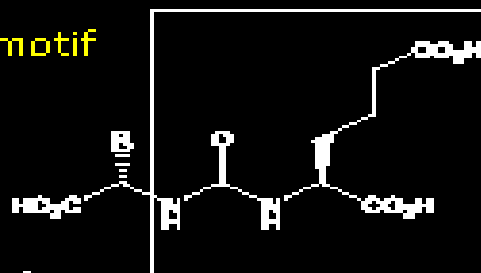

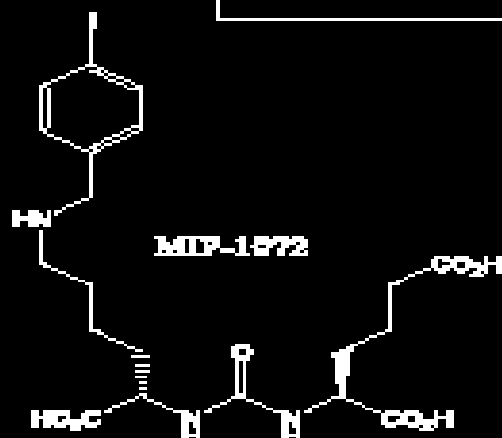

MIP-1072



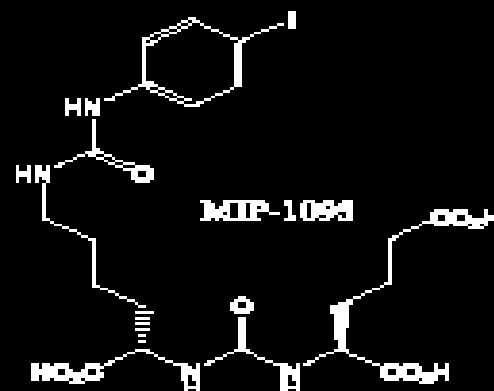

MIP-1094



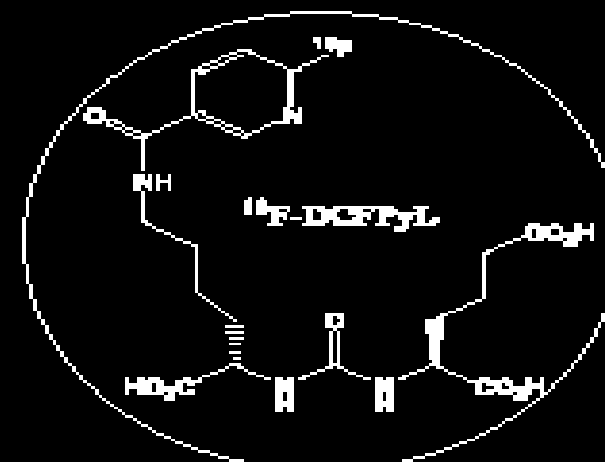

Second NIH Agent 2017
Commercialization underway

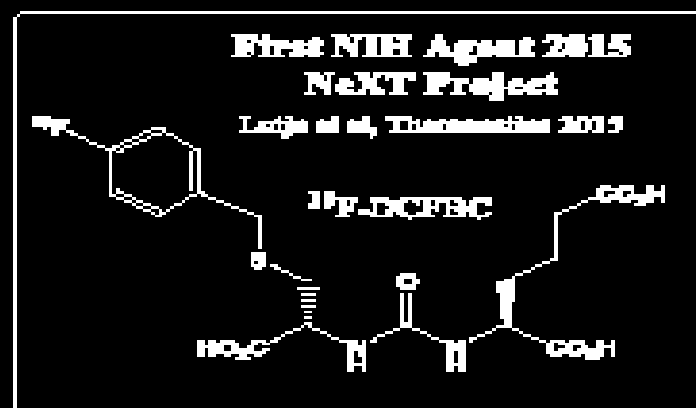

First NIH Agent 2015
NeXT Project

Loije et al, Theranostics 2015

Case report

69-year old man, S/P RP 6 years ago, PSA=0.25ng/ml
(¹⁸F-DCFBC PET)



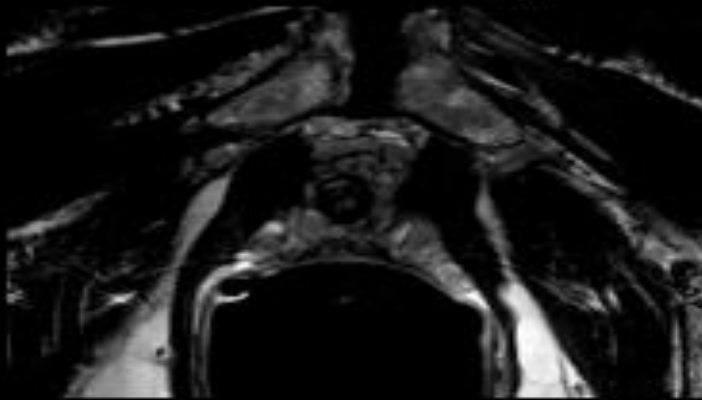

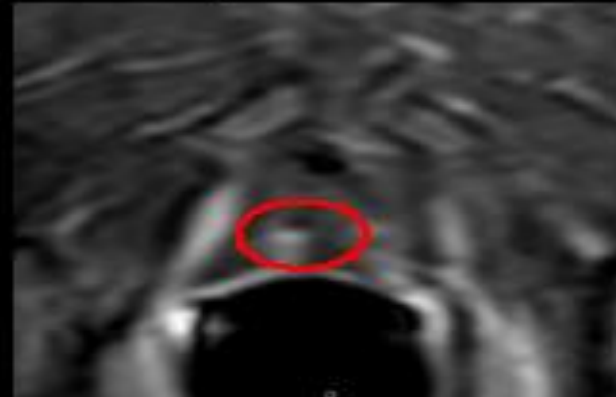

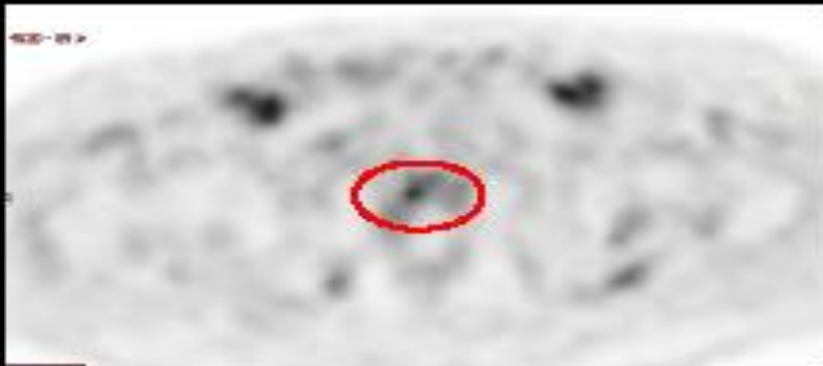

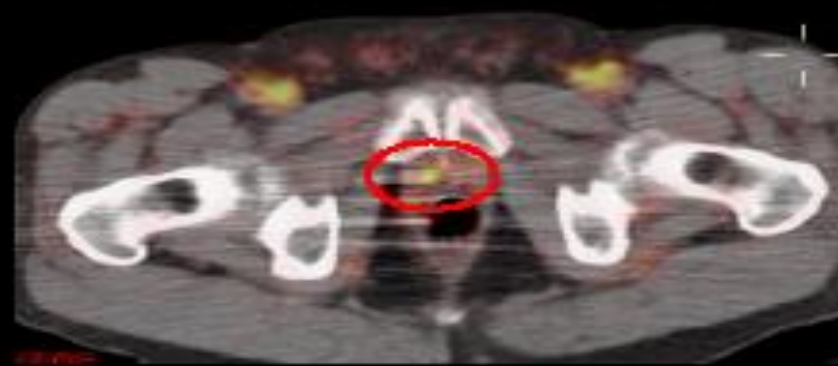

Recurrent disease

Recurrent disease detected by ^{18}F -DCFBC



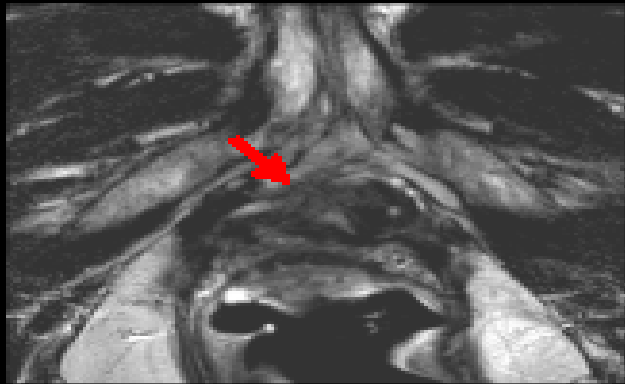

Axial T2W MRI



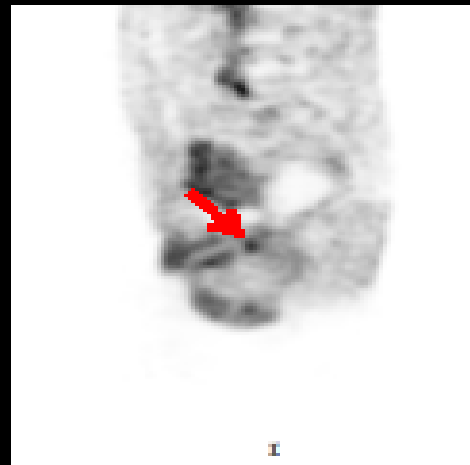

Sagittal
 ^{18}F -DCFBC PET

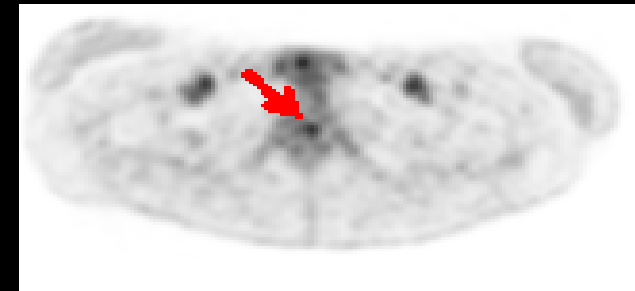

Axial ^{18}F -DCFBC
PET

58-year old man, S/P radical prostatectomy, PSA=1.4ng/ml
with recurrence at anastomosis

Local recurrence

Local Recurrence: DCFPyI PET/CT



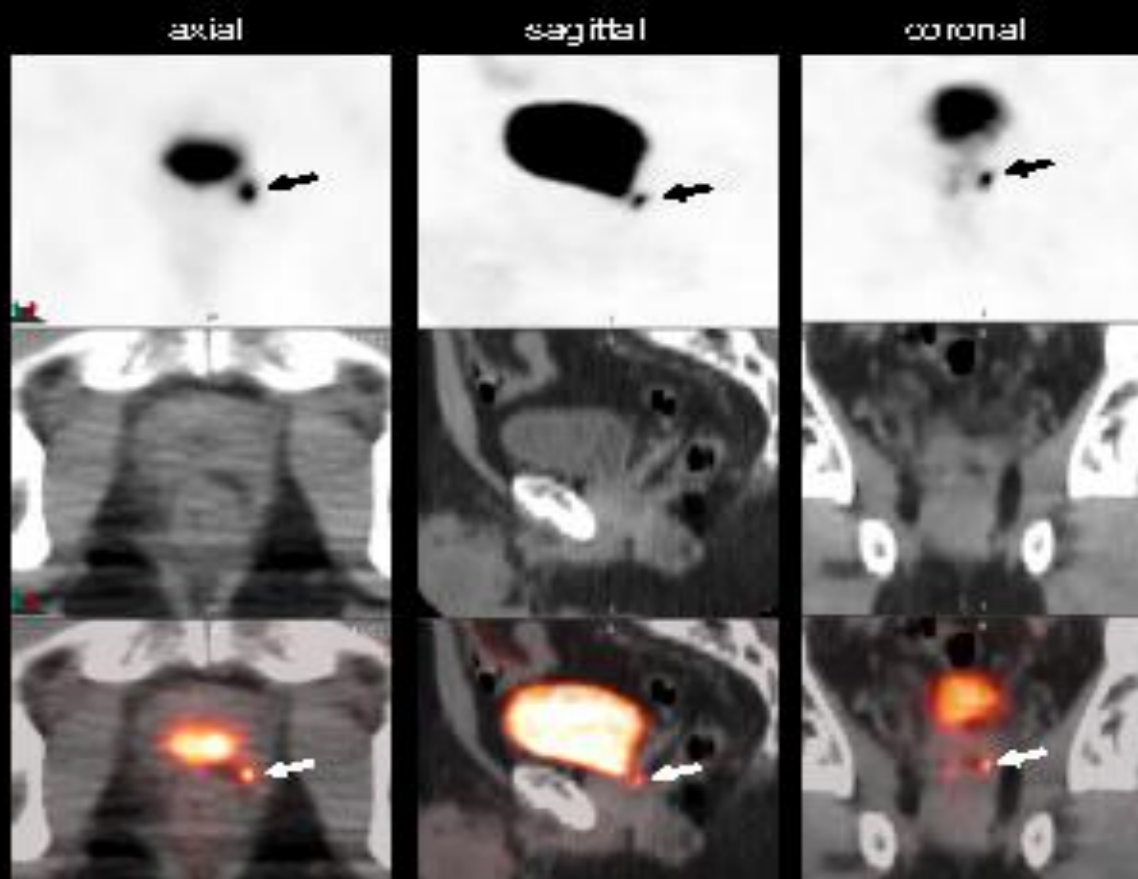

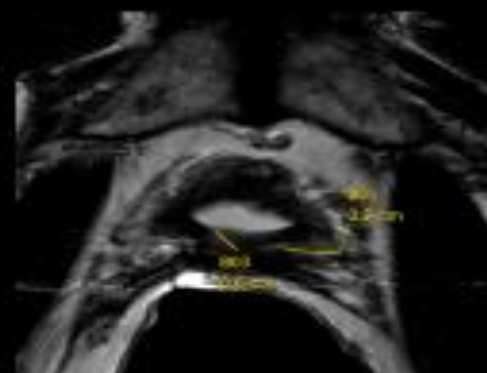

Liza Lindenberg



Esther Mena

Status post-prostatectomy (2007) Recent PSA (10/02/17) = 1.29 ng/mL.

Local recurrence

Local Recurrence DCFPyL PET/CT



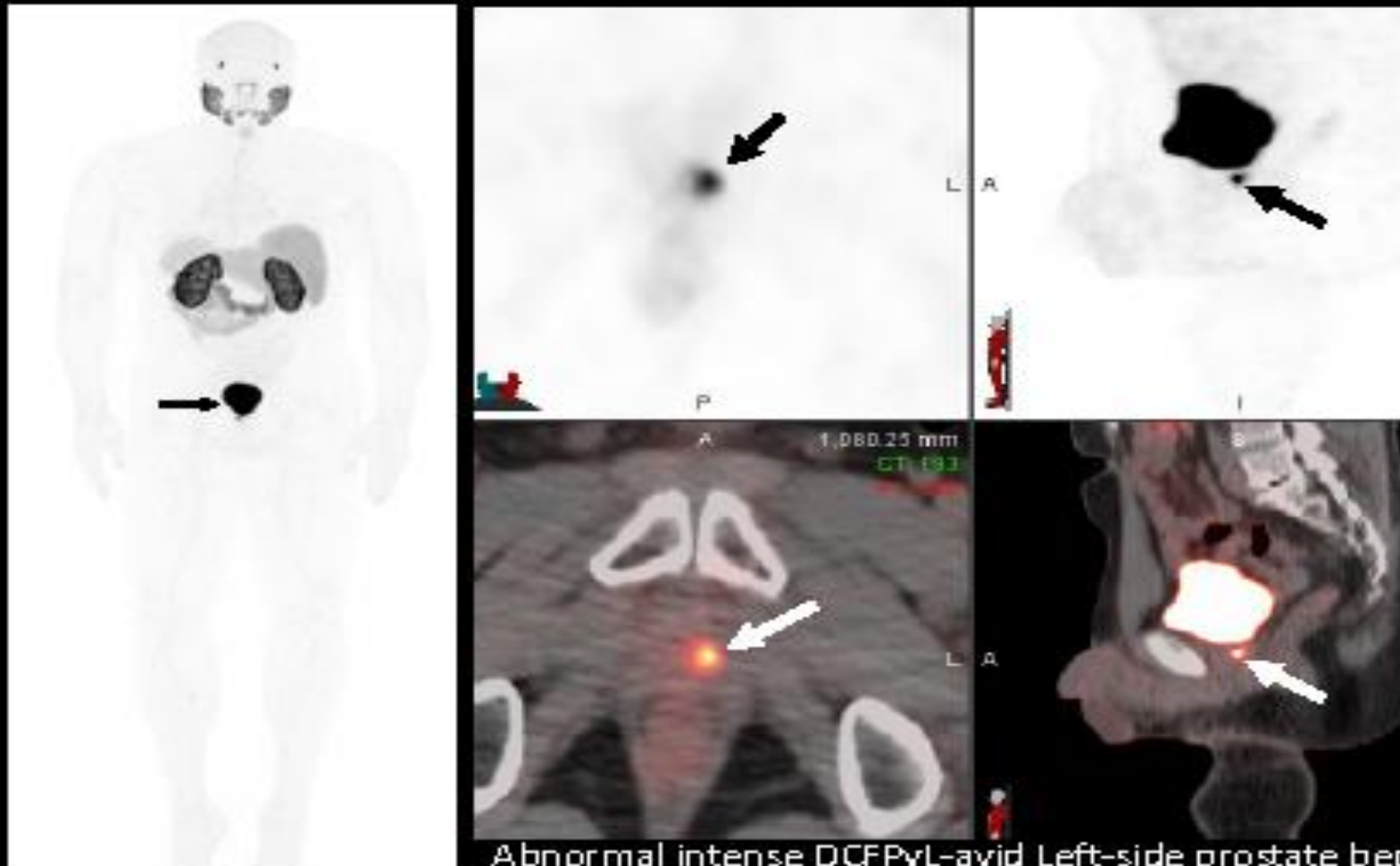

Protocol 17-C-0109_BCR; DCFPyL #006 s/p Prostatectomy in 2013 (multifocal carcinoma, Gleason score 3+3, negative margins (staged pT2c pNx). Salvage radiation therapy 70.2 Gy from 03 to 05 2014. Post-radiation PSA nadir was 0.040 in 5/2015. Rising with PSA, now 3.09 ng/mL on 09/22/2017



Deb Citrin

Traditional imaging

Traditional Imaging of Prostate Cancer

- Transrectal Ultrasound (TRUS) for guiding prostate biopsies
- Computed Tomography (staging)
- Tc-99m MDP Bone Scans
- Plain radiographs of the bone

Computed tomography

Computed Tomography



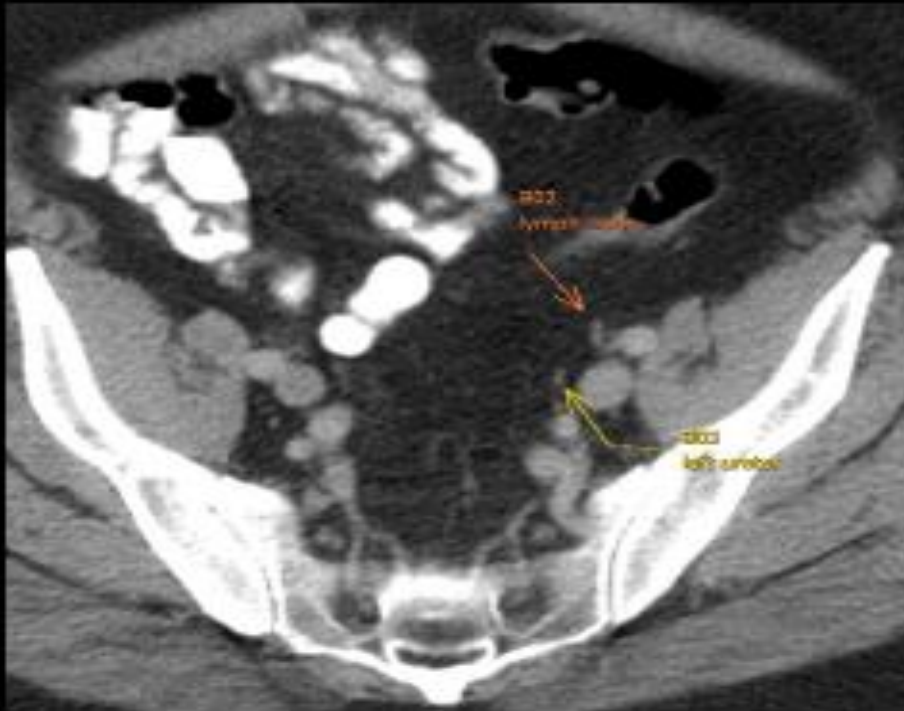

- For nodal staging, based on diameter/shape of the node
 - False negatives: small nodes harboring cancer
 - False positives: large inflammatory nodes
- For bone staging:
 - Osteoblastic lesions: benign or malignant?
 - Is disease live or dead?

Bone scan

Bone Scan



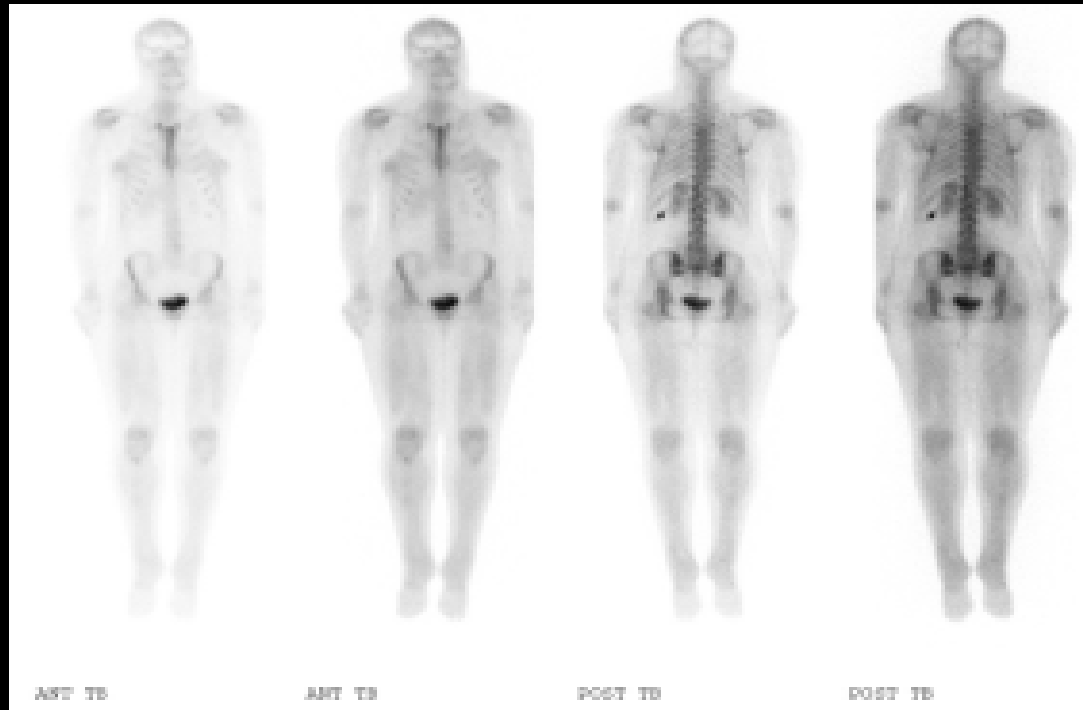

- Insensitive for small bone lesions
- Non specific (benign lesions)
- Difficult to localize lesions
- Takes 3-5 hours

Lymph node metatases

Lymph Node Metastases



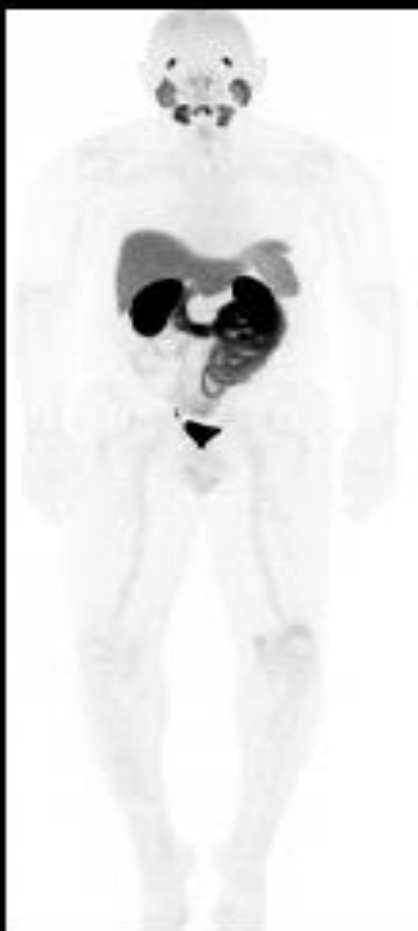

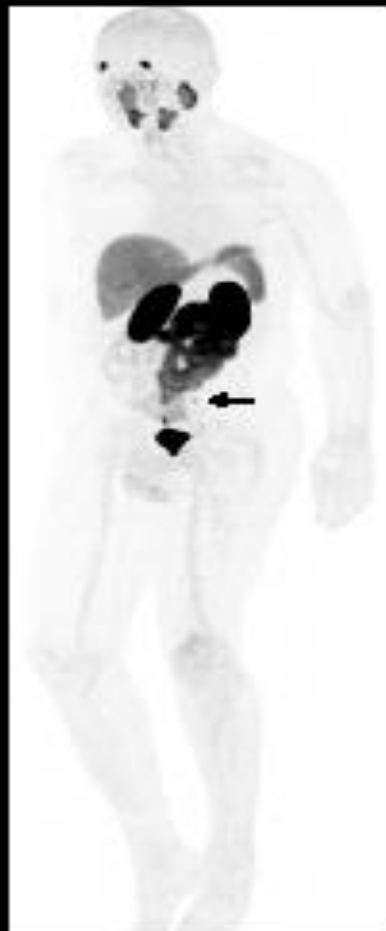

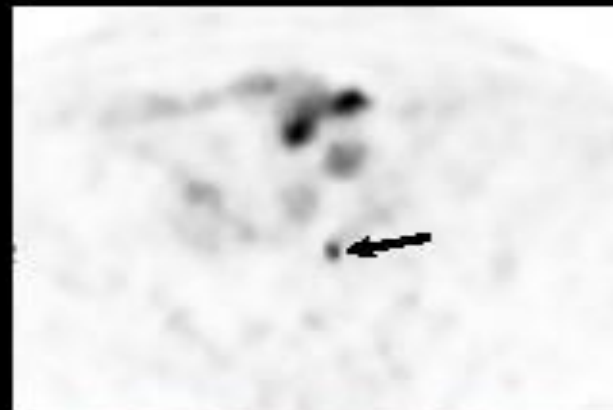

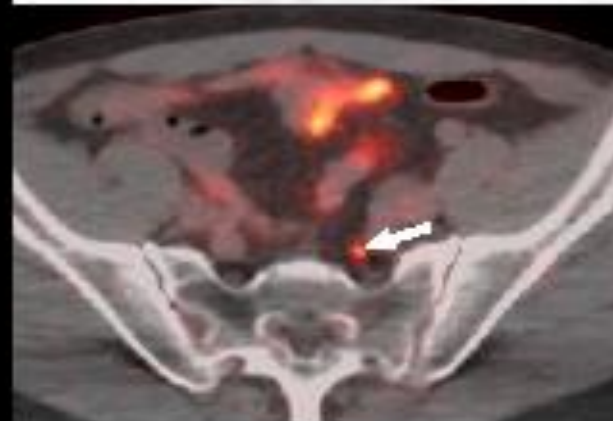

Status post-radical prostatectomy (03/2017), pT3a pN0 M0, Gleason 4 + 3 with tertiary pattern 5 with extraprostatic extension. PSA (11/29/2017) = 0.40 ng/mL

Lymph node recurrence

Lymph Node Recurrence



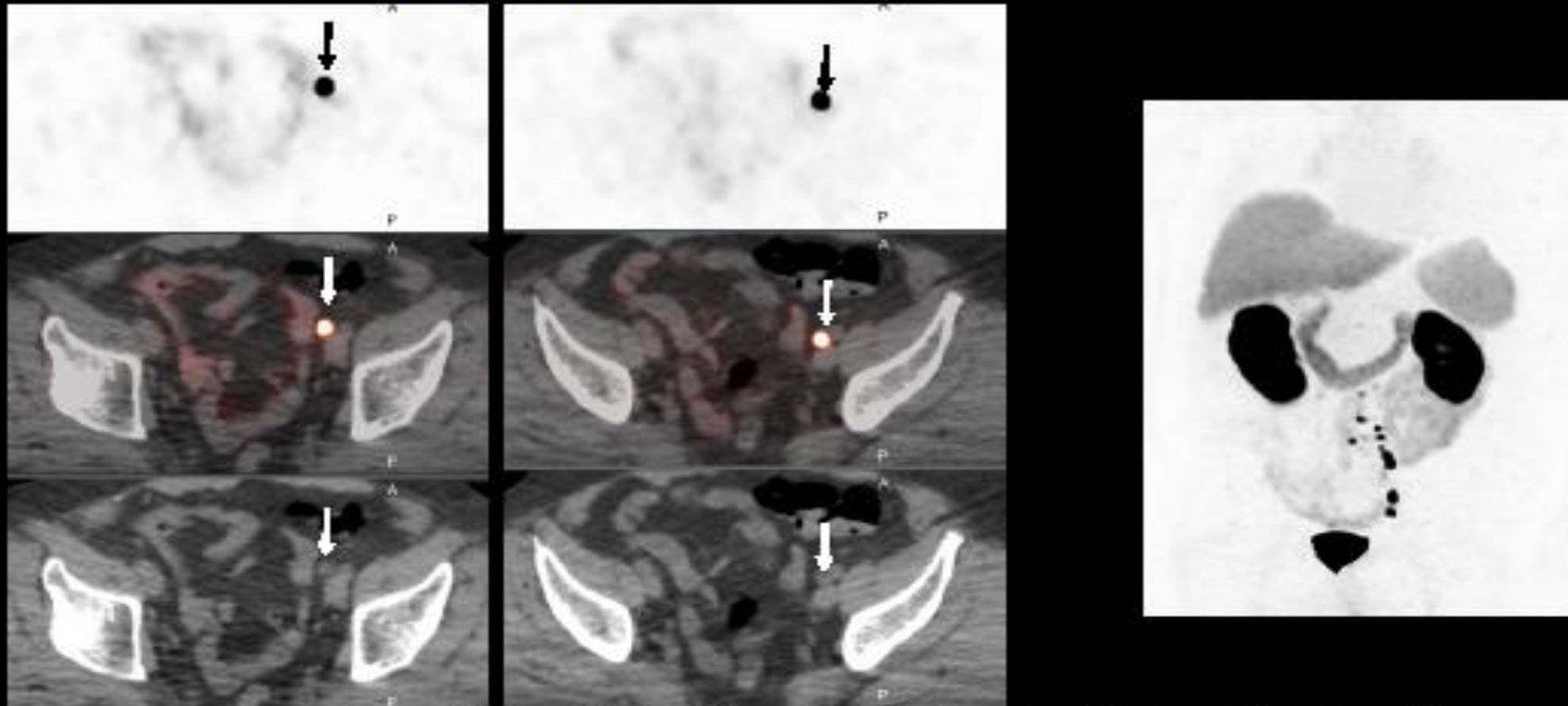

72 year old male with prostate adenocarcinoma, s/p prostatectomy (2009) stage IIb:
pT2cN0 Gleason 7 (4+3) PSA (01/09/2018) = 7.42 ng/mL.

Lymph node and bone metastases

Lymph node and bone metastases



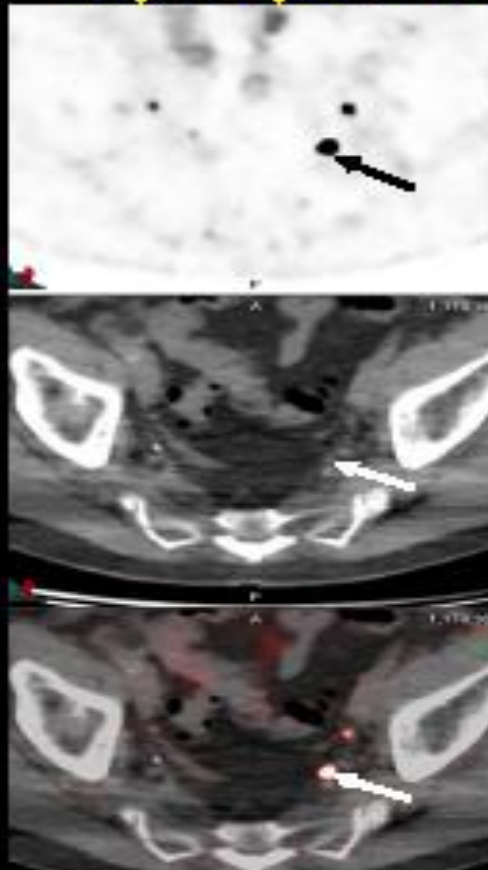

DOT-Py₂ and venous phase CT image of right iliac lymph node (7 mm)



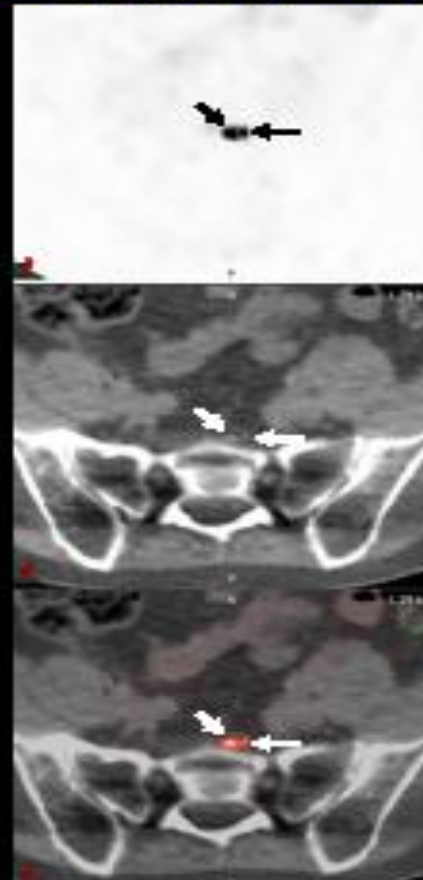

DOT-Py₂ and subacute phase CT image of sacral lymph nodes



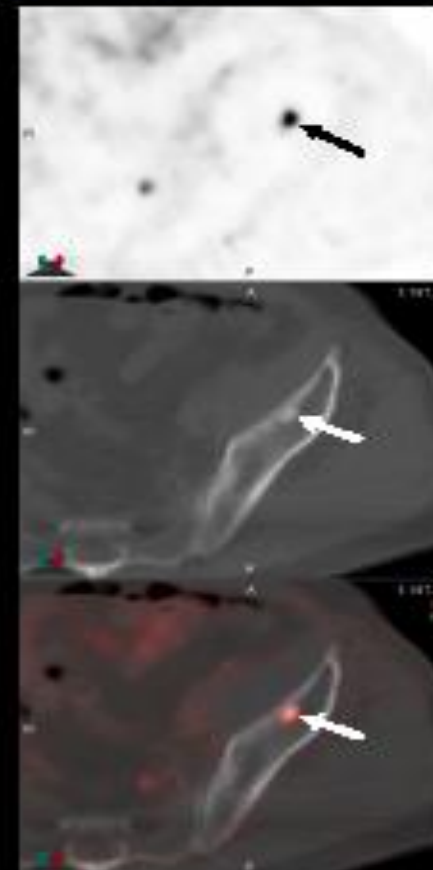

DOT-Py₂ and venous phase CT image of right iliac bone lesion (11 mm)

s/p prostatectomy
08/2010, Gleason
4+3=7 with SV
extension, negative
margins.
PSA (11/29/2017)=
13.29 ng/mL

Case report

17C-0089 - DCFPyL # 0011 (RG) 08/17/2017- PSA= 5.61 ng/mL

DCFpyL PET/CT



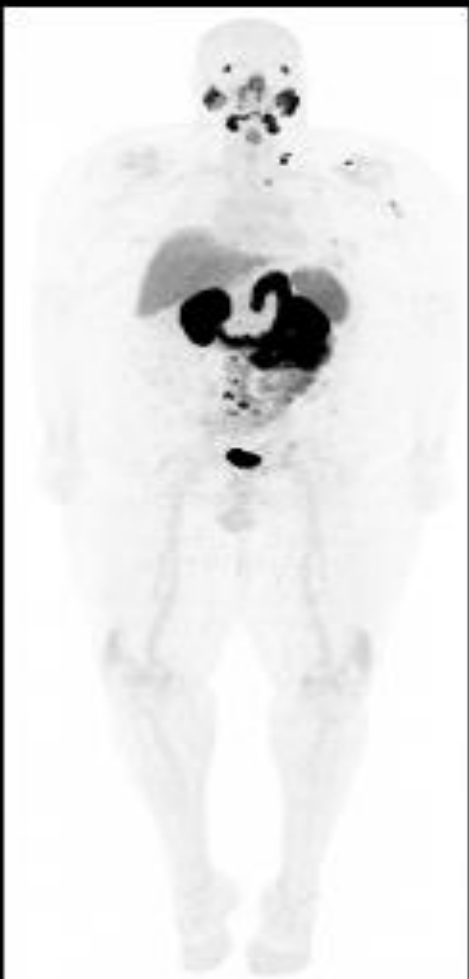

NaF PET/CT



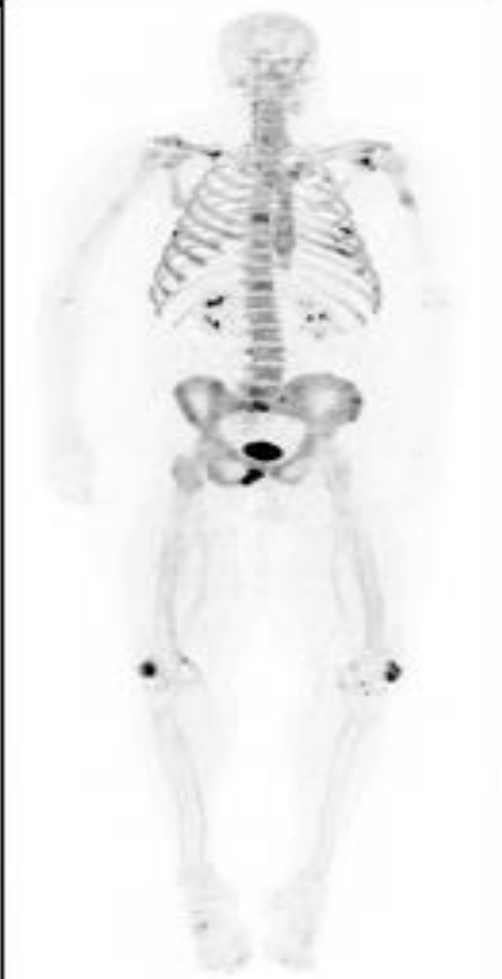

DCFpyL PET/CT



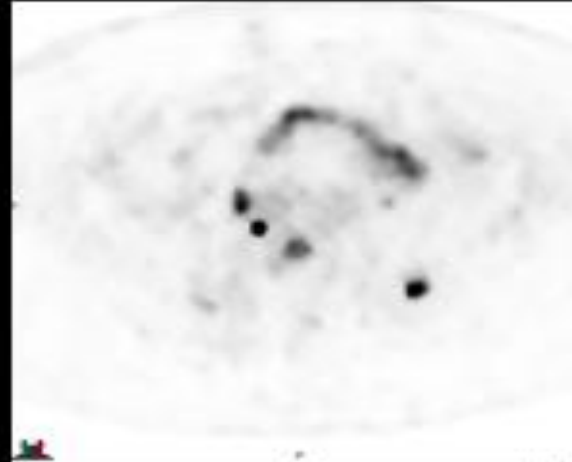

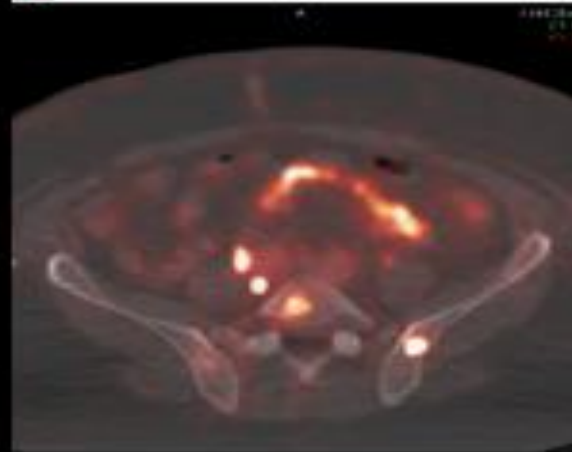

NaF PET/CT



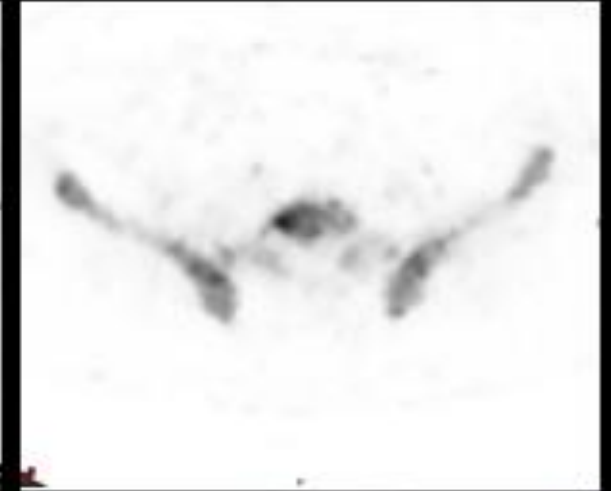

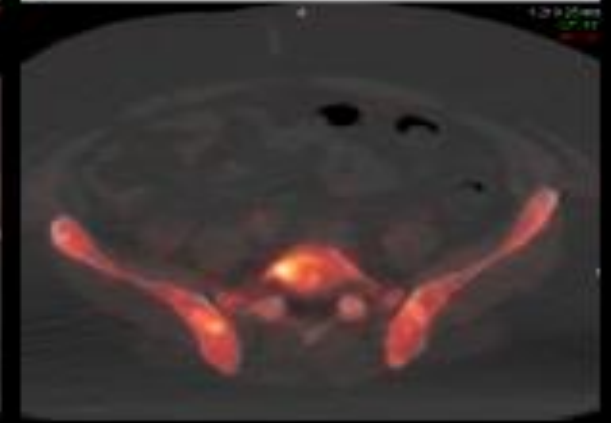

Case report

Protocol 17-C-0109

BCR; DCFPyL #032

^{18}F -DCFPyL PET/CT imaging

01/18/2018

55 year old male with intermediate-risk prostate cancer (GS 3+3, PSA 14 [pre-tx], cT1c, s/p EBRT + LDR brachytherapy implant + short-term ADT [completion of therapy 05/2015], who presents with biochemically recurrent disease [PSA doubling time of about 4 months]. PSA[01/18/2018]= 4.32 ng/mL



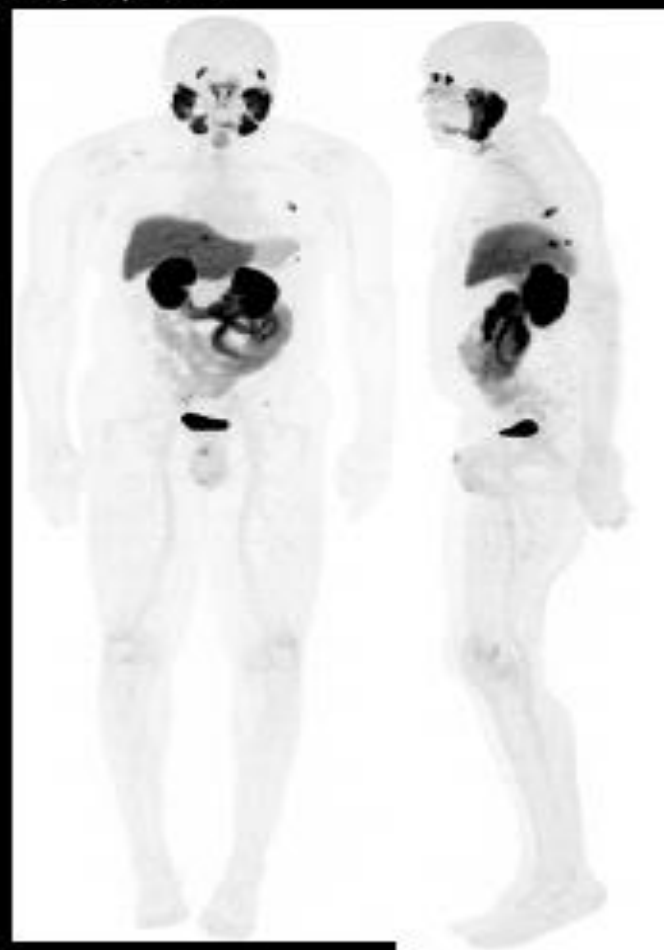

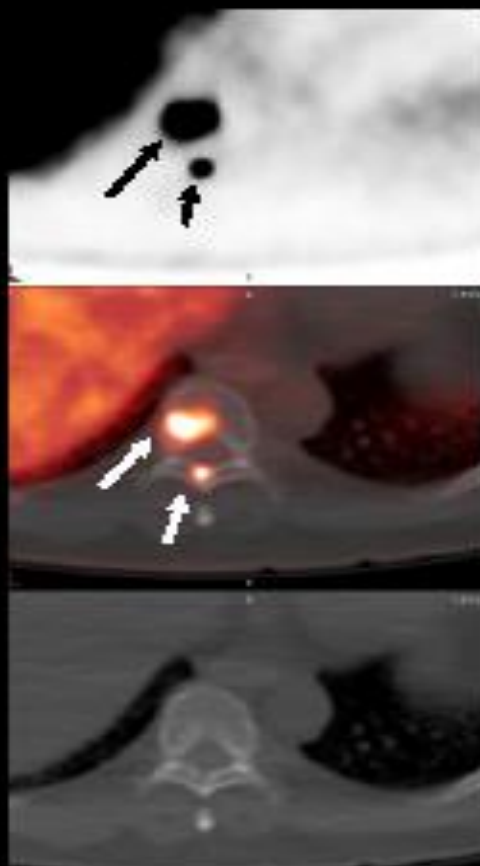

DCFpyL-avid foci in R side and posterior elements of T9 vertebra body



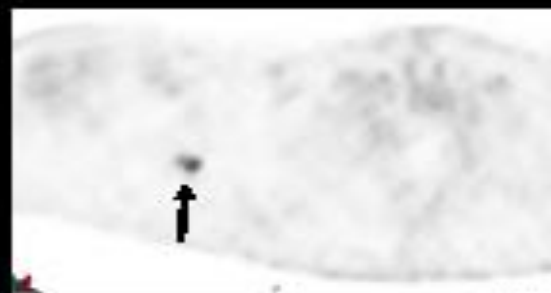

DCFpyL-avid focus in the right scapula



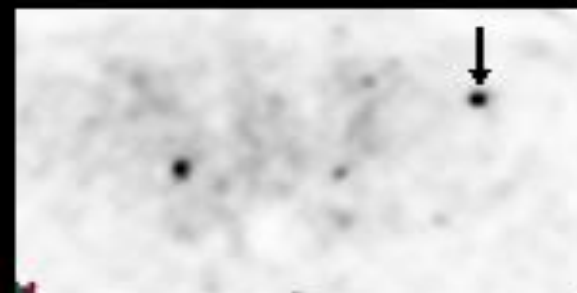

DCFpyL-avid focus in the inferior and anterior aspect of the left iliac bone

Case report

Protocol 17-C-089
DC FPyL #080_FU
7999063

Response to ADT

¹⁸F-DCFPyL PET/CT imaging

01/03/20

PSA: 13.59 ng/mL

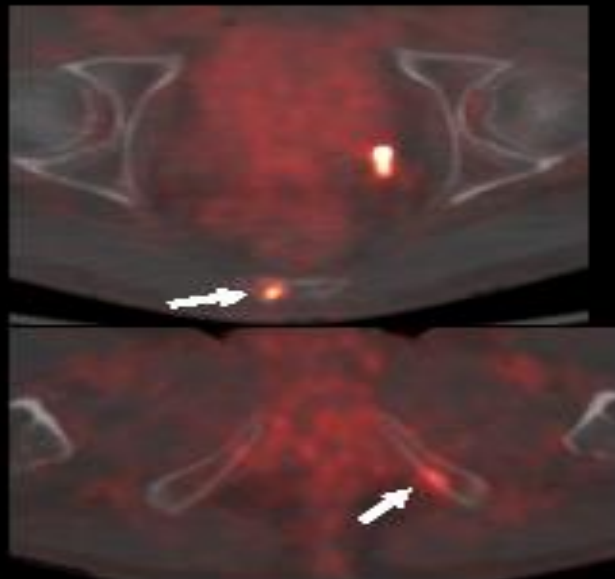

DCFPyL-avid sclerotic bone lesions
at the R lower sacrum and Left
ischium

¹⁸F-DCFPyL PET/CT imaging

10/05/20

PSA: 0.04 ng/mL

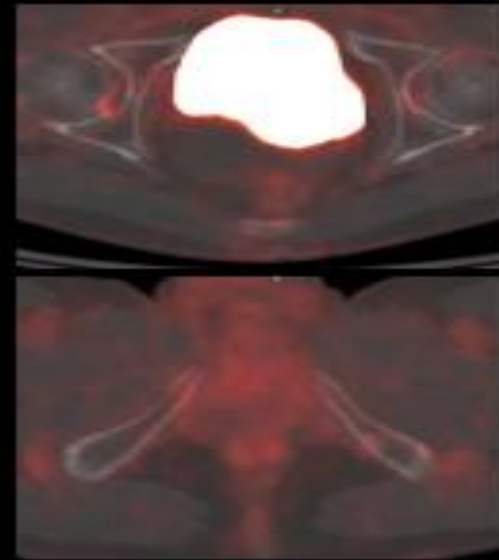

Interval complete resolution of the DCFPyL
uptake at the bone sclerotic lesions (R
lower sacrum and L ischium)- sclerotic
persists but the PSMA-PET uptake has
resolved.



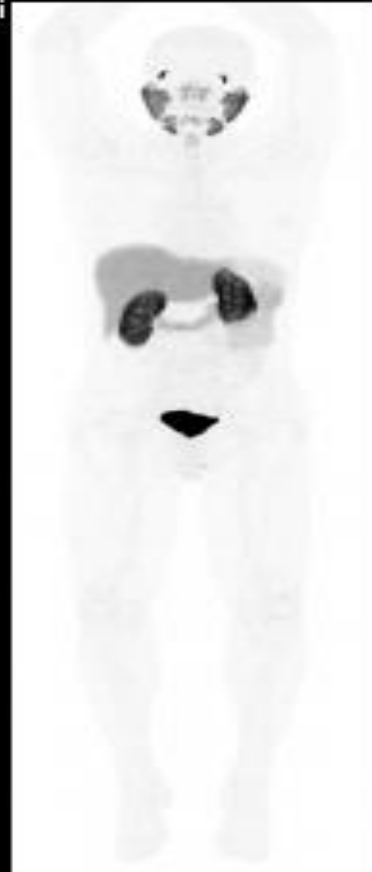

Radionuclides

α - vs. β -Particle Radionuclide Therapy



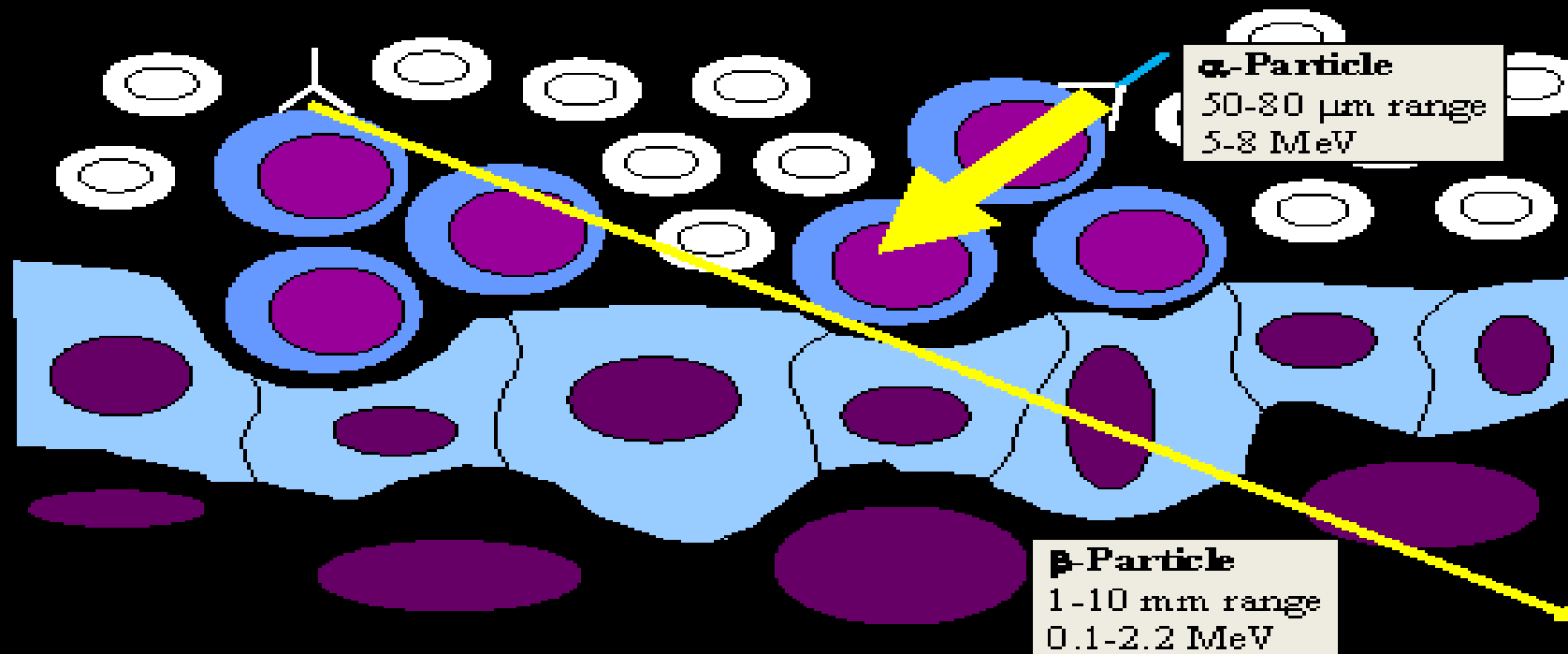

Case report

^{68}Ga -HBED-CC
03.12.13

3,3 GBq ^{177}Lu -
PSMA617 03.02.14

4,0 GBq ^{177}Lu -
PSMA617 5.05.14

^{68}Ga -HBED-CC
14.7.14



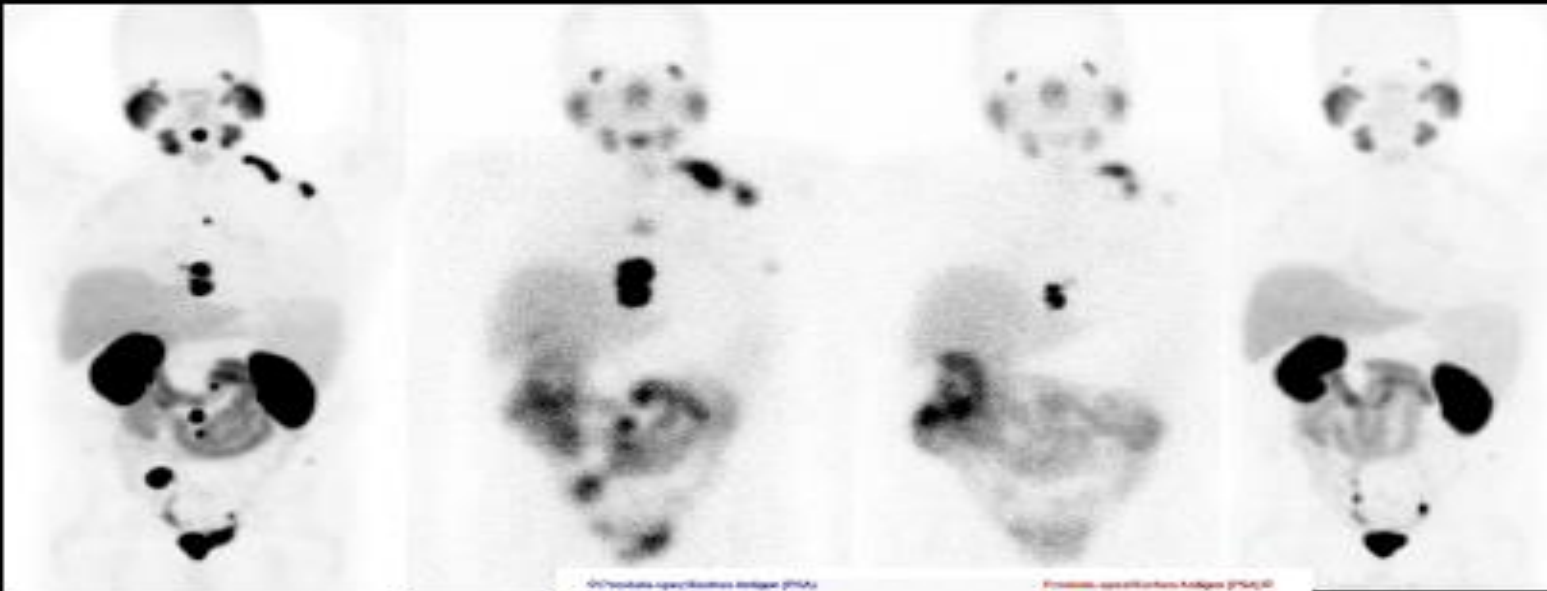

Freddie Giesel

Frank Lin



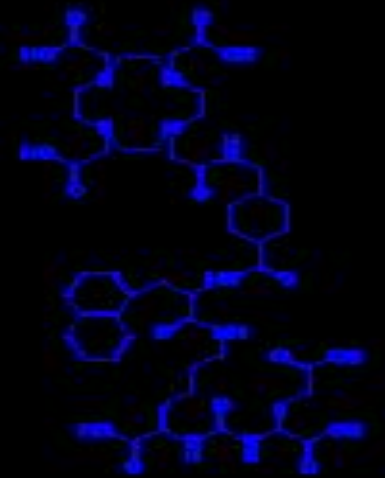

^{177}Lu -PSMA617

Case report

4.2014



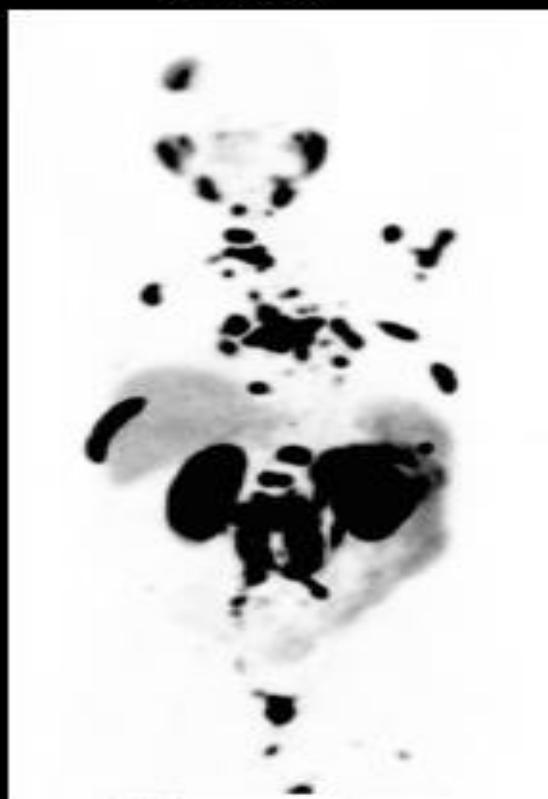

Prior to therapy

8.2014



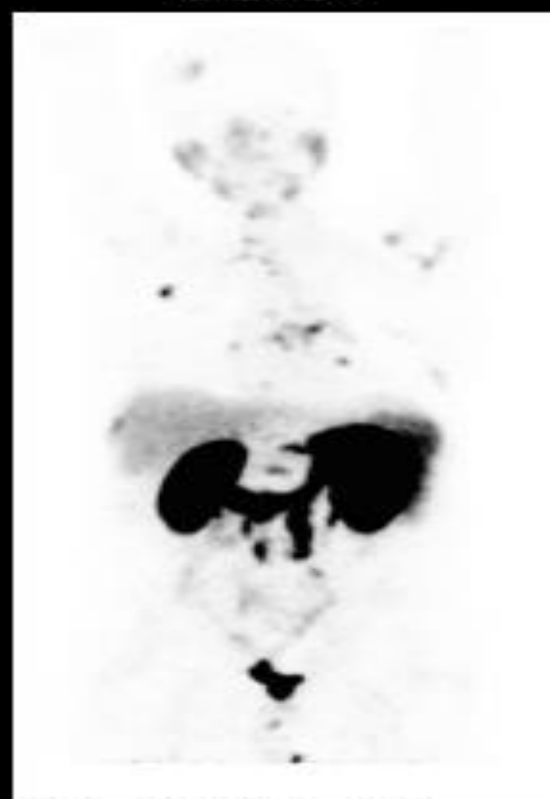

2 x 8 MBq ^{225}Ac

12.2014

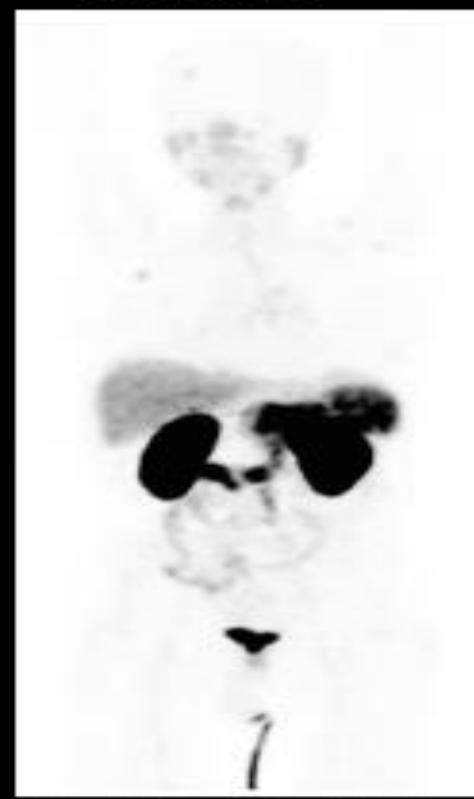

3 x 8 MBq ^{225}Ac

Case report

Protocol 17C-0089
DCFPyL # 00xx
Small cell variant

DCFPyL PET imaging



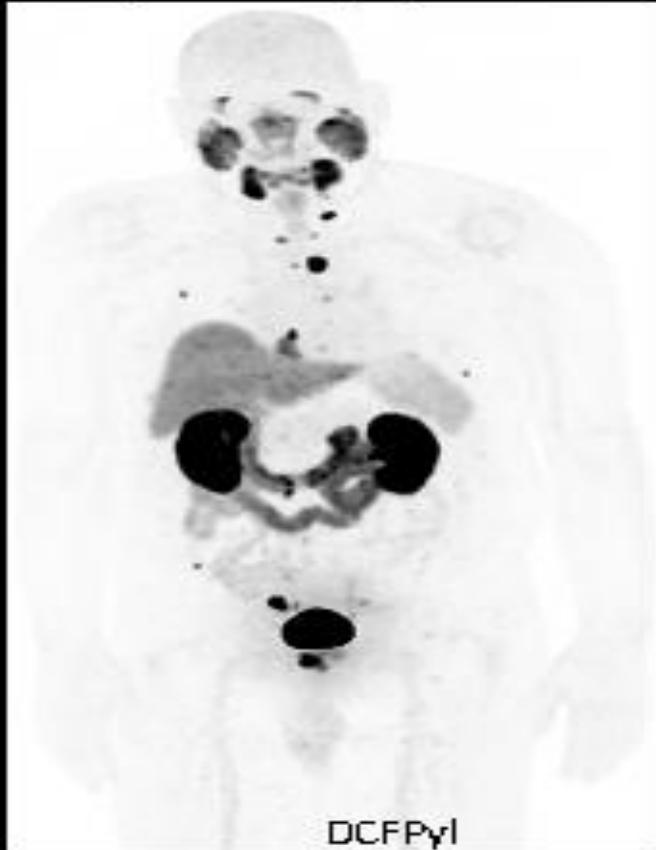

DCFPyL

FDG PET imaging



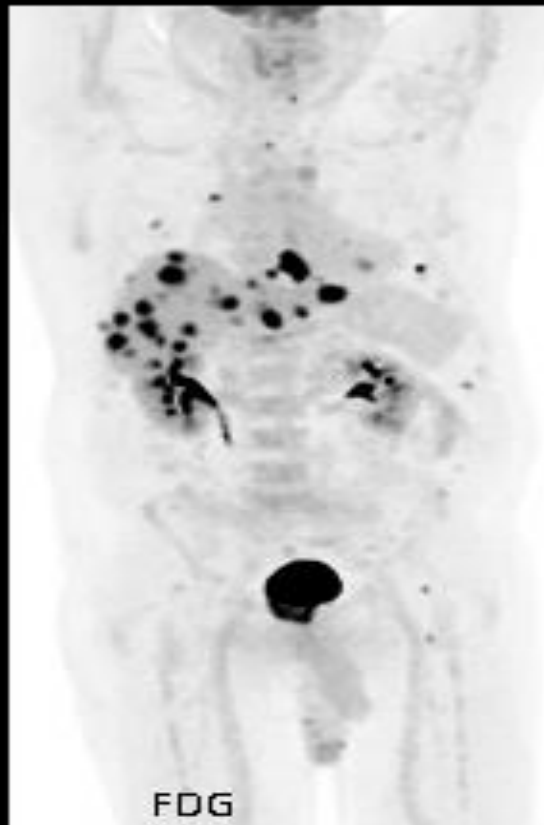

FDG

No significant abnormal DCFPyL uptake within the multiple FDG-avid liver lesions or within the FDG-avid bilateral pulmonary nodules

SUMMARY

PSMA PET/CT Summary

- PSMA PET imaging is a breakthrough technology for detecting recurrent and metastatic prostate cancer
 - Earlier and more precise therapy for recurrent disease
 - Better chance of cure
- PSMA can also be used for Targeted Radionuclide Therapy to kill cancers harboring PSMA+ cells
 - Efforts are ongoing to maximize treatment while minimizing side effects
 - PSMA “Window” may limit true extent of disease extent

SUMMARY

Overall Summary

- Diagnosis of prostate cancer is aided by use of MRI that can localize tumors for image guided biopsy (vs. random biopsy)
- MRI can be used to follow patients on active surveillance
- Once a patient undergoes therapy they can recur:
 - PSMA PET/CT is most sensitive modality for detecting recurrence
 - Disease can progress to metastatic disease
 - PSMA PET can be used to monitor patients although CT and bone scan are still the standard of care

Acknowledgments

MIP

Baris Turkbey
Liza Lindenberg
Yolanda McKinney
Esther Mena
Steve Adler
Dagane Daar
Thieu Hoa
Philip Eclarinal
Alicia Forest
Juanita Weaver
Stephanie Hamon
Sherif Mehralivand
Marcin Czarniecki
Mirna Martinez
Sonia Gaur
Clayton Smith
Matthew Greer
Karen Wong
Gary Griffiths
Frank Lin
Freddy Escorcia
Elaine Jagoda
Hisataka Kobayashi

Urology

Peter A. Pinto

Interventional Radiology

Brad Wood
Eliot Levy
Richard Chang
Venkatesh Krishnasamy (Kavi)
Sheng Xu

Radiation Oncology

Deborah Citrin
Lindsay Rowe

Medical Oncology

Ravi Madan
William Dahut
David VanderWeele
James Gulley
Anna Couvillon

Pathology

Maria Merino
Lab of GU Cancer Pathogenesis
Kathleen Kelly
Adam Sowalsky

JHU

Martin Pomper
Steve Rowe

CC Radiology

Elizabeth Jones
Ronald Summers
Les Folio
Ashkan Malayeri
Nathan Lay

GIT

Raisa Freidlin
Thomas Pohida

Biometrics Branch

Joanna Shih
Radiation Biology
Murali Cherukuri
Kazu Yamamoto
Jeff Brender

PET Department

Michael Channing
Peter Herscovitch

Image Probe Development Center

Rolf Swenson
Falguni Bhattacharyya
Ana Opina
Olga Vasalatiy
Haibo Wu

Tech Transfer

Tom Clouse

